SUOLIKIRURGIAA GYNEKOLOGEILLE

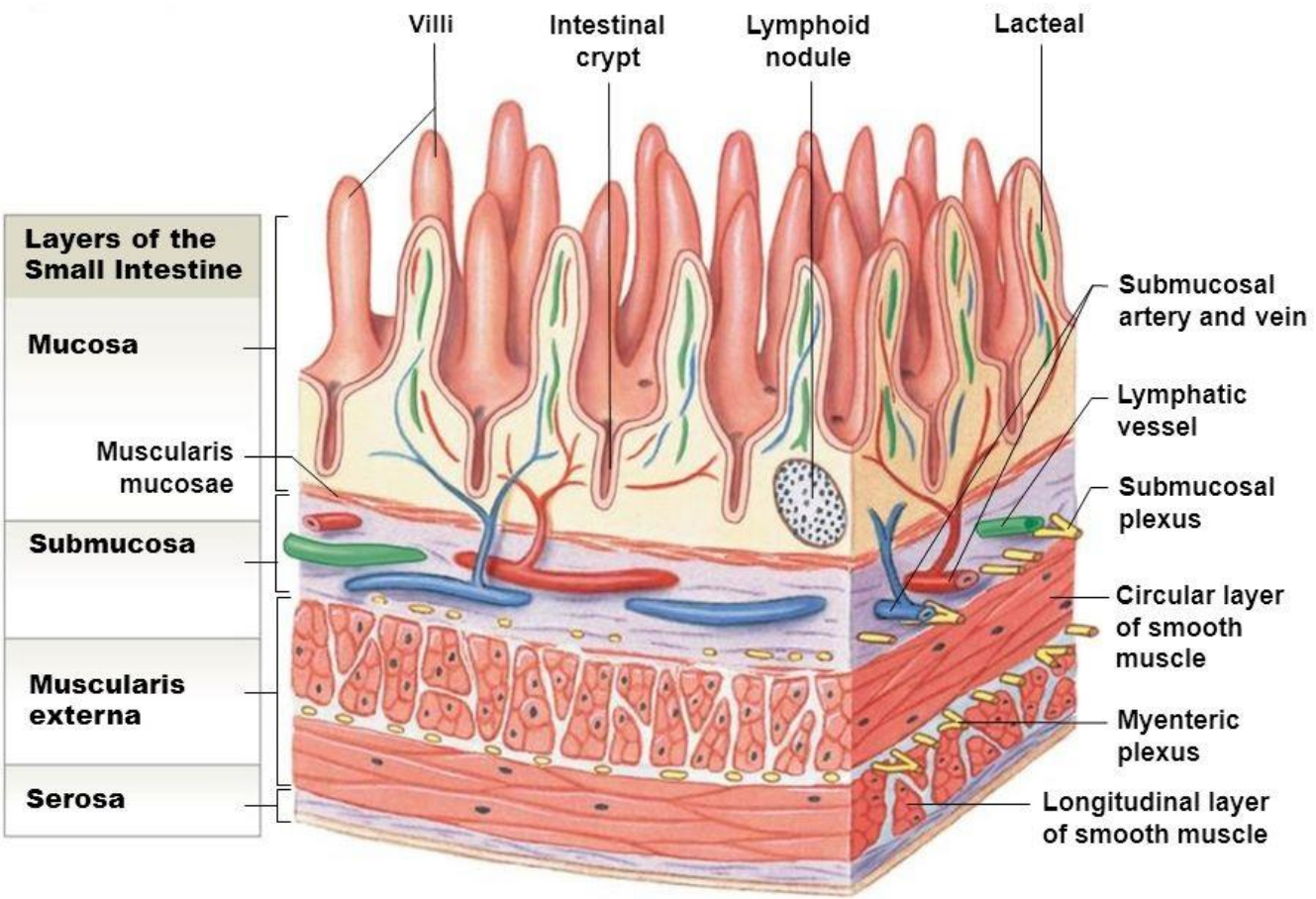
Anu Carpelan

31.10.2019

AIHEET

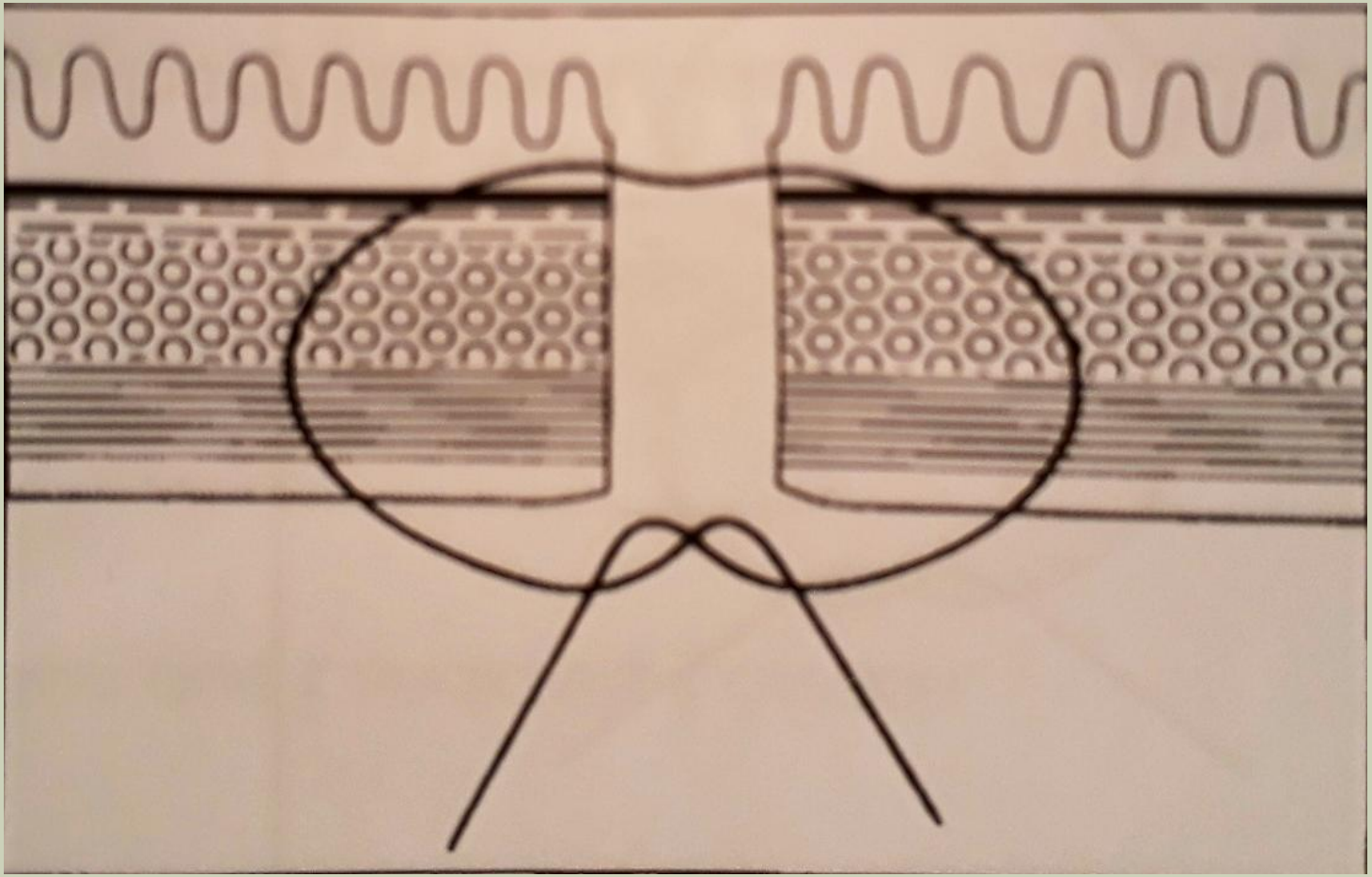
- Vähän anatomiaa
- Suolen ompelu
- Suoliresektiot ja -saumat
- Avanteet

SUOLEN SEINÄMÄ



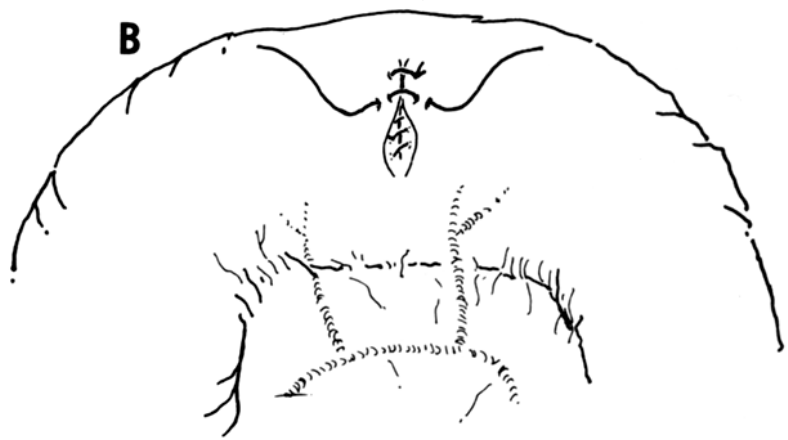
The organization of the intestinal wall

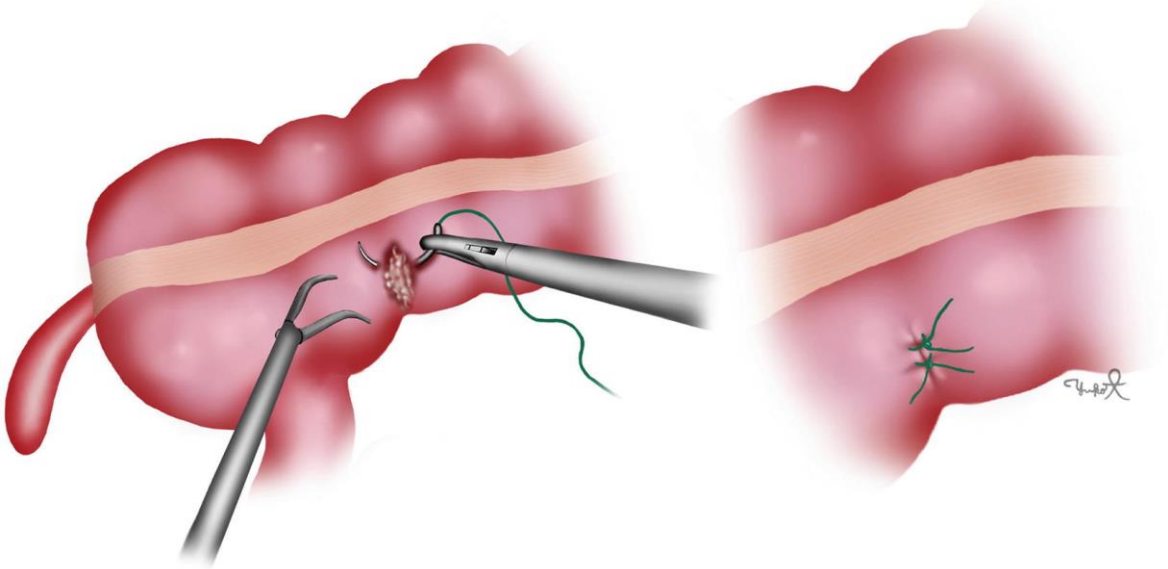
SEROMUSKULAARINEN OMMEL



SUOLEN OMPELU

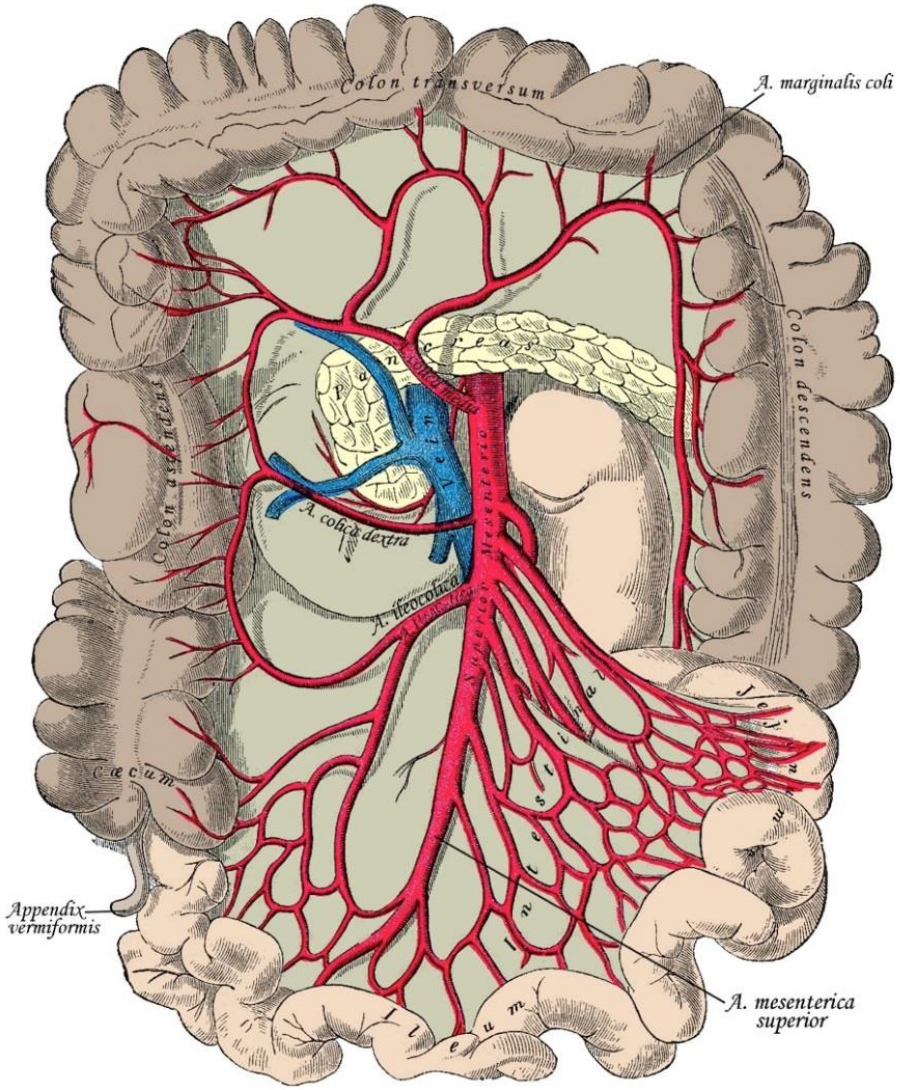


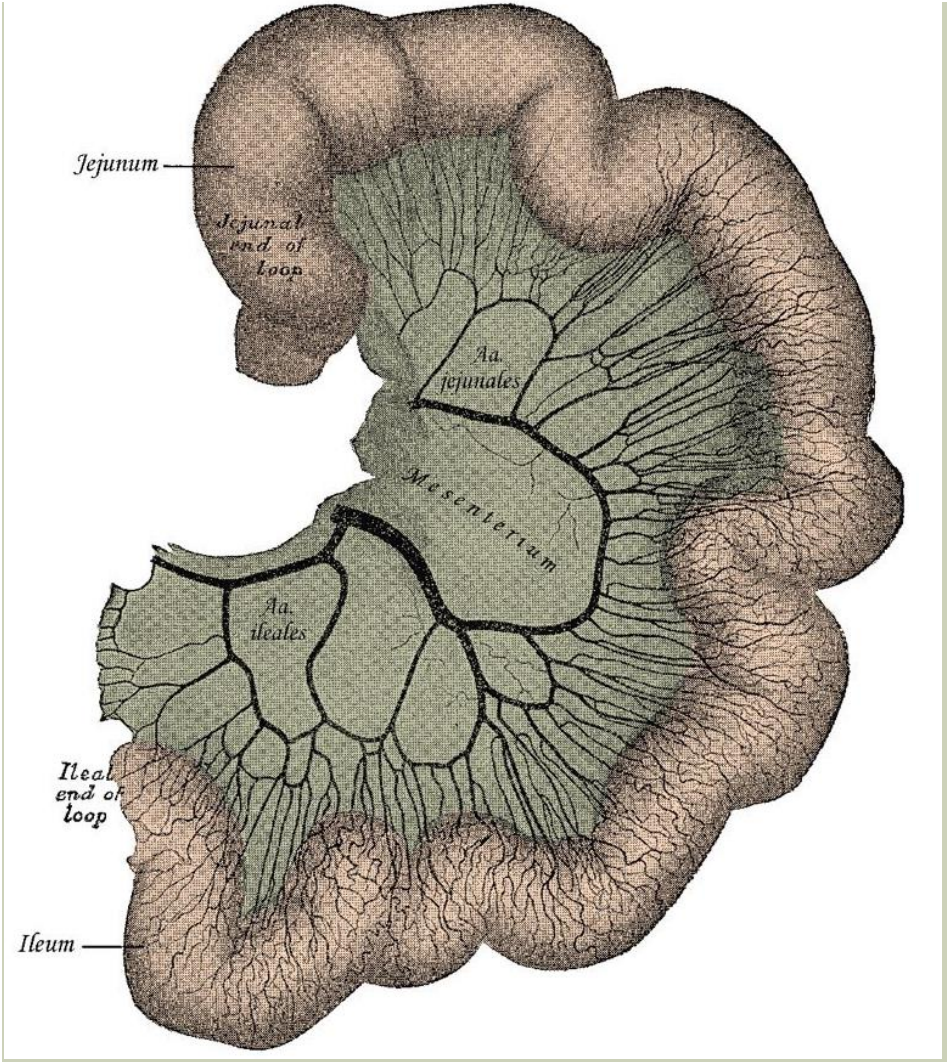




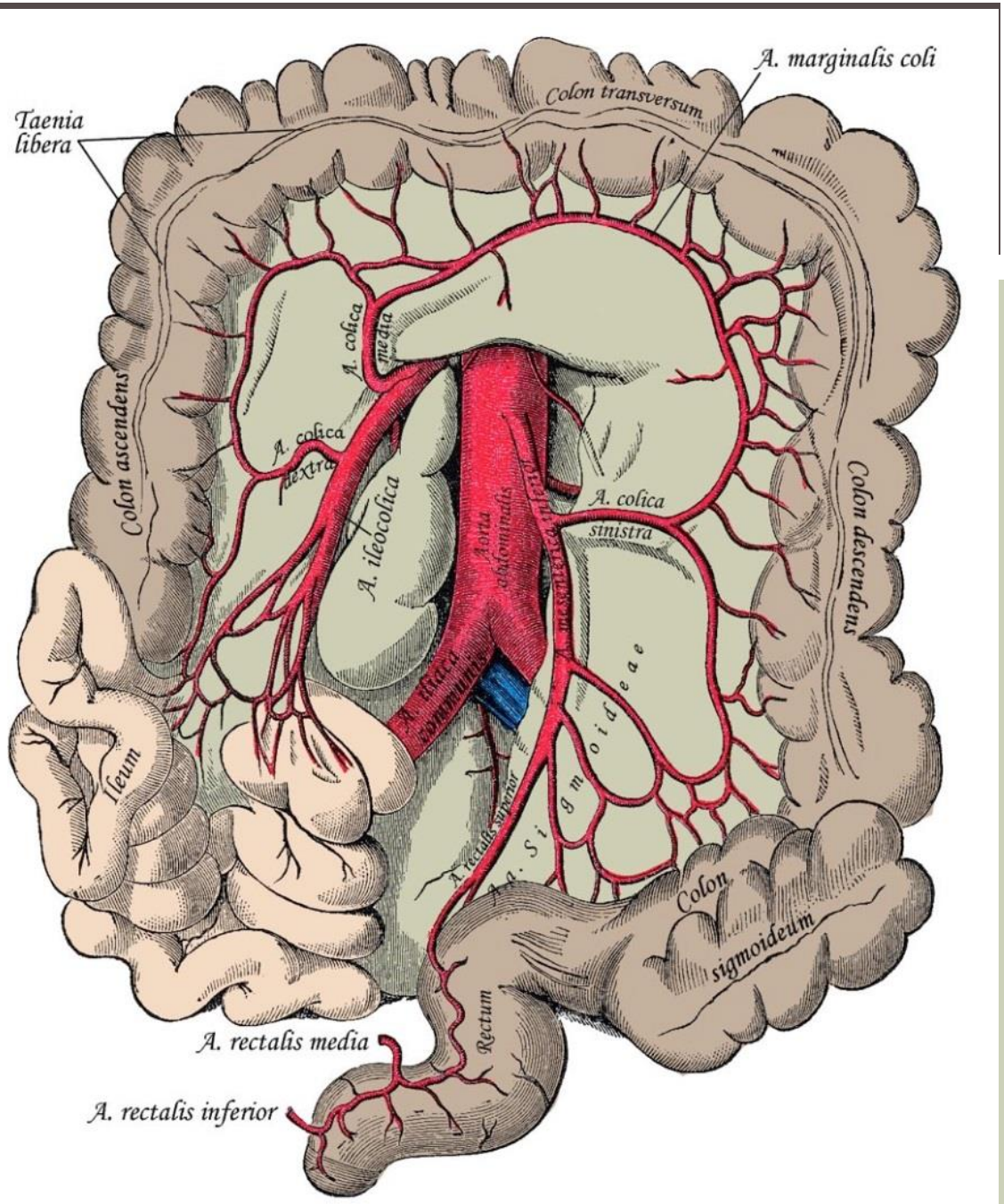
- Suolen kulkusuuntaan nähden poikittain

SMA

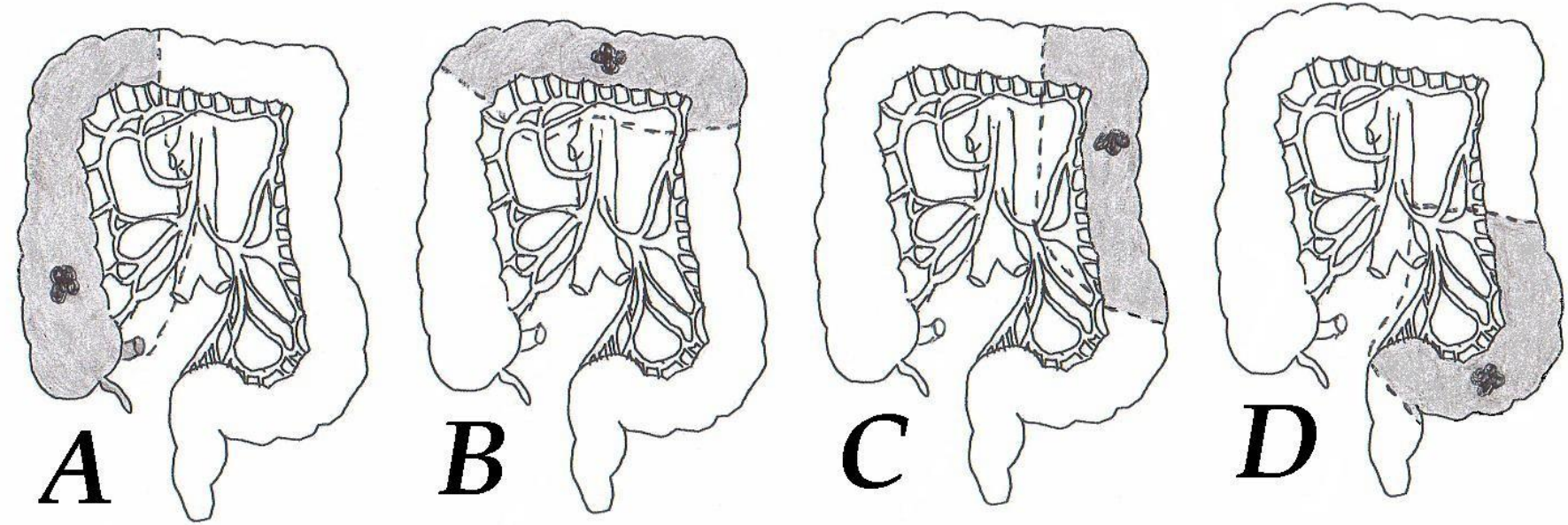

Colon transversum
A. marginalis coli
Colon descendens
Colon ascendens
A. colica dextra
A. ileocolica
Caecum
Appendix vermiformis
A. mesenterica superior


Jejunum
Jejunal end of loop
Aa. jejunales
Mesenteriam
Aa. ileales
Ileal end of loop
Ileum

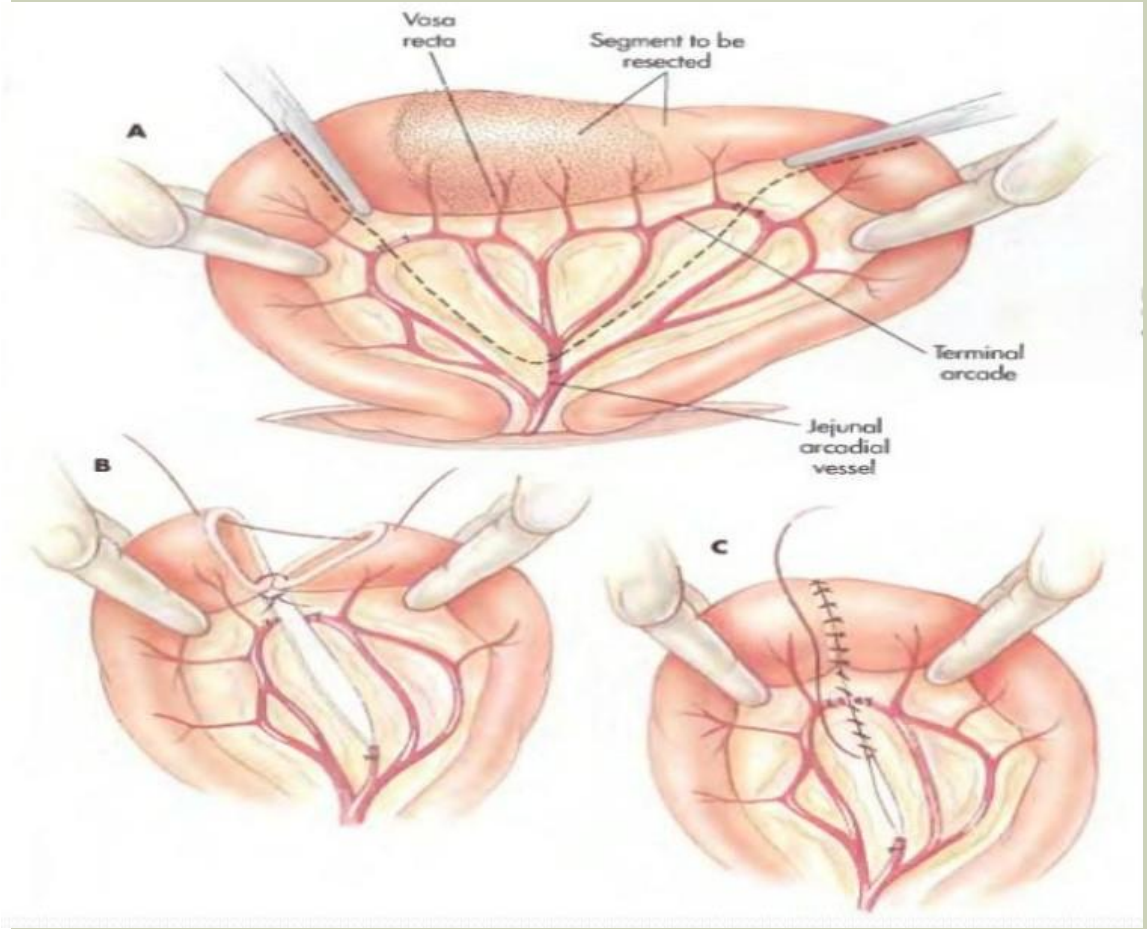
IMA

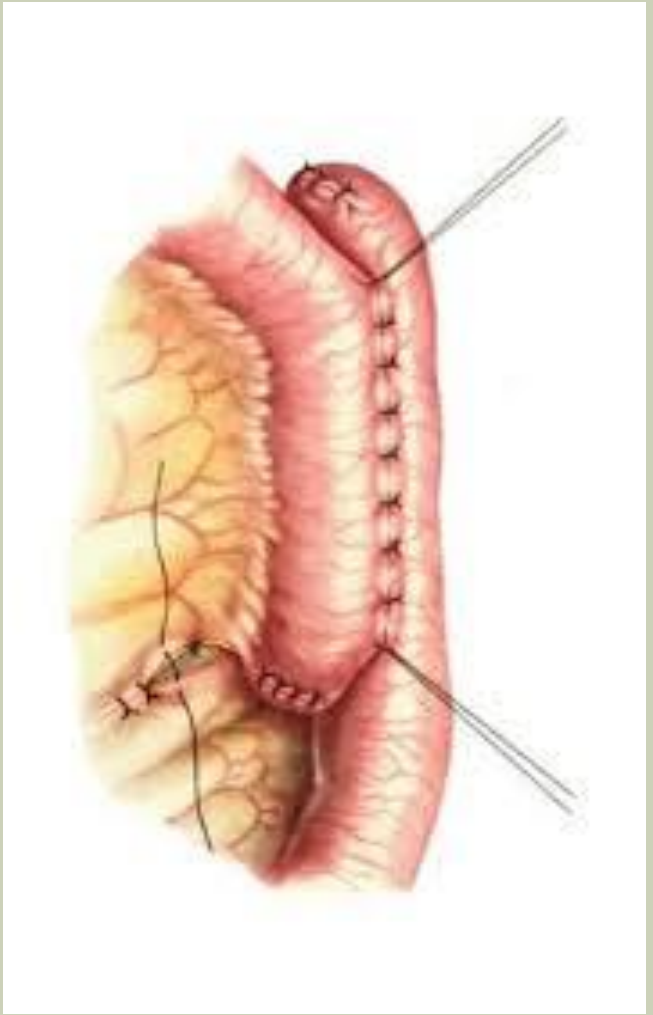

A. marginalis coli
Colon transversum
Taenia libera
A. colica media
A. colica dextra
Colon ascendens
A. ileocolica
Aorta abdominalis
A. colica sinistra
Colon descendens
Ileum
Aa. Sigmoideae
A. rectalis superior
Colon sigmoideum
Rectum
A. rectalis media
A. rectalis inferior

PAKSUSUOLEN TYPISTYKSET

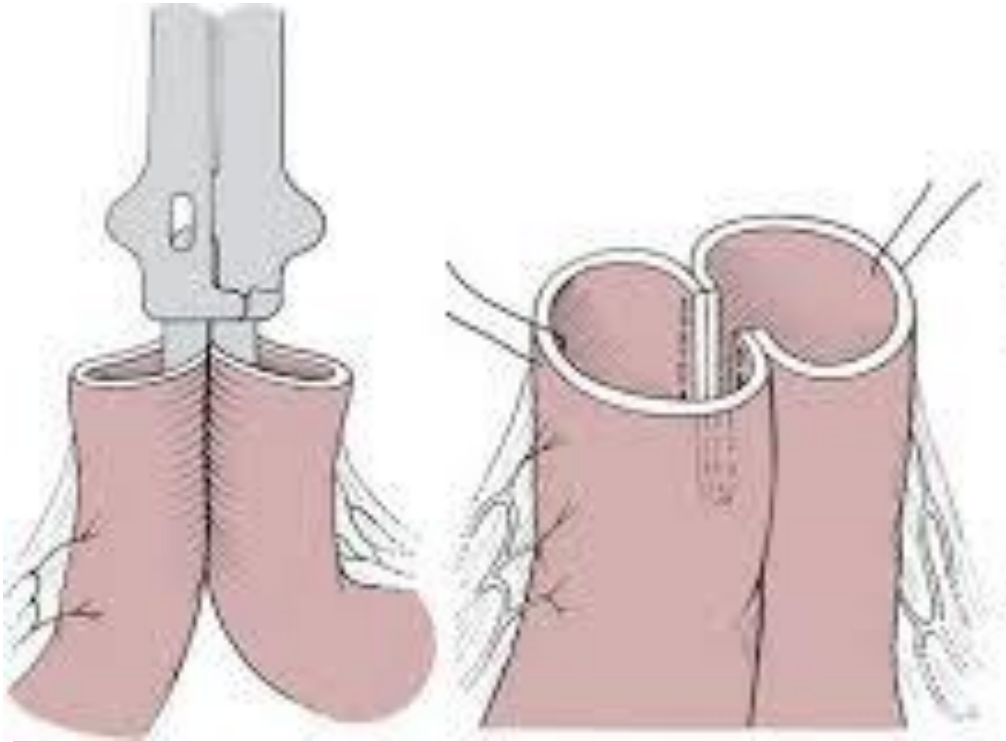


OHUTSUOLIRESEKTIO JA KÄSISAUMA



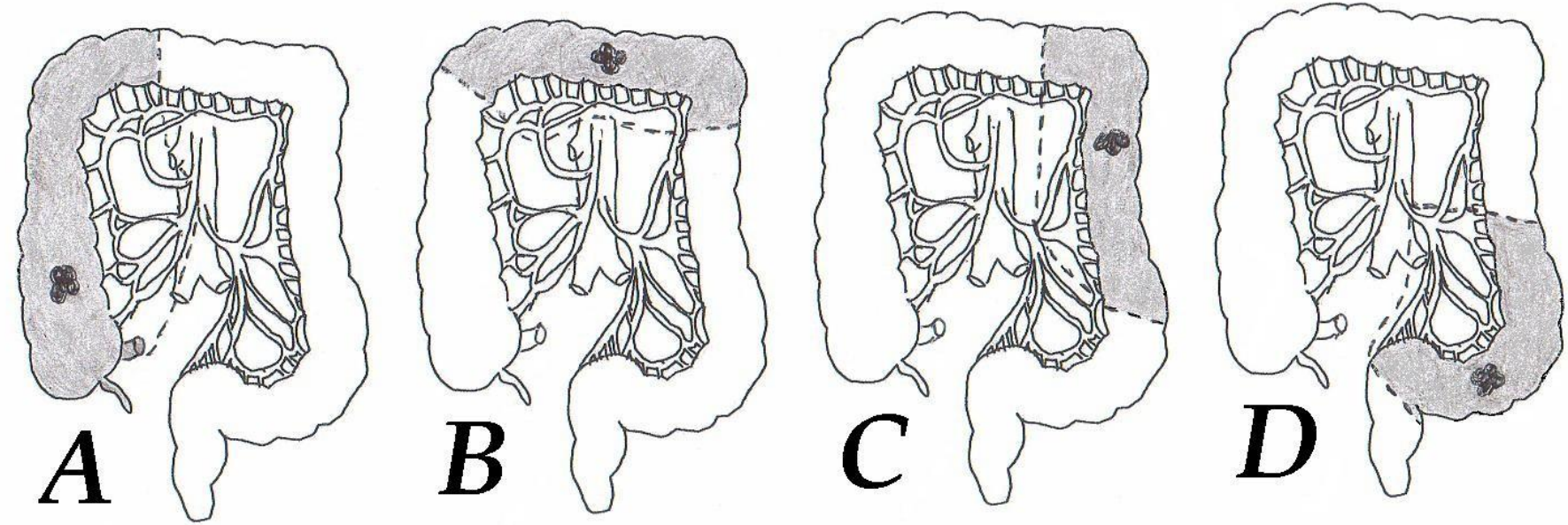


KONESAUMA

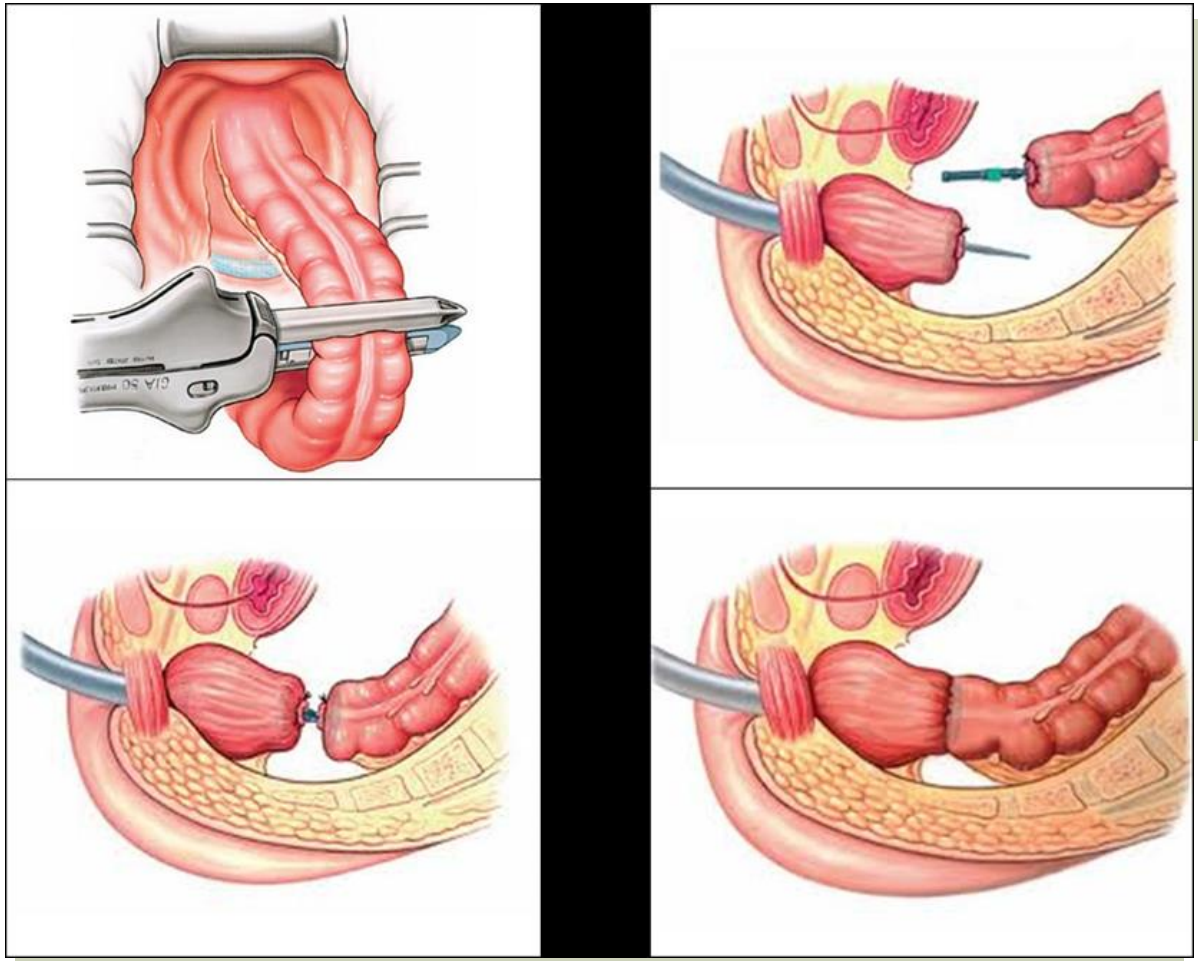




PAKSUSUOLEN TYPISTYKSET



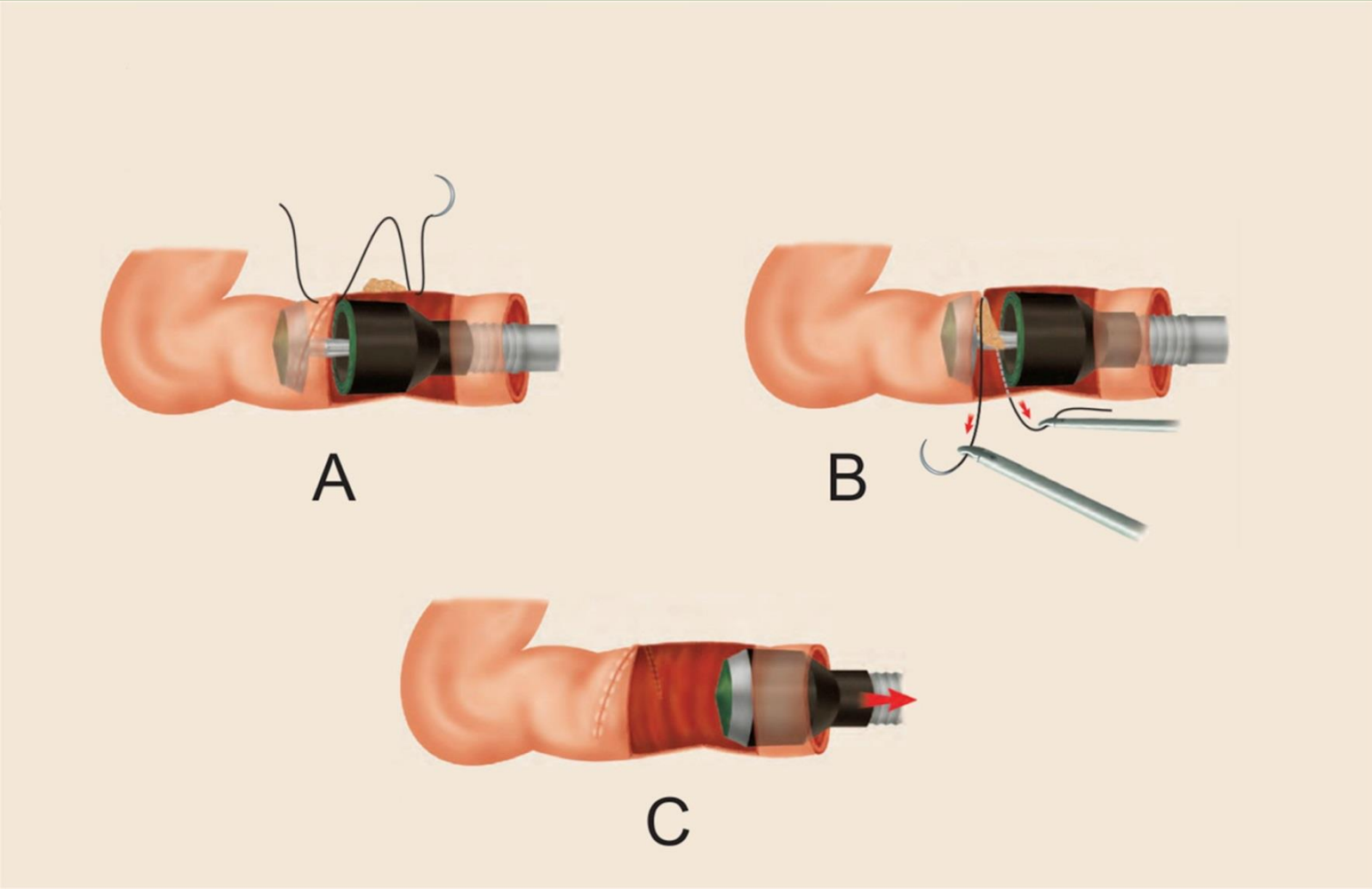
ANTERIORINEN RESEKTIO





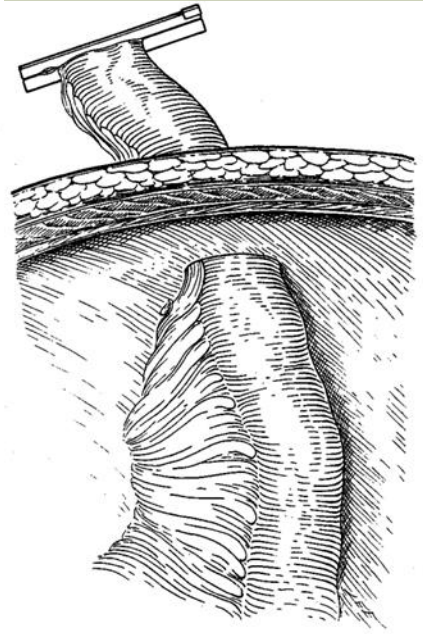


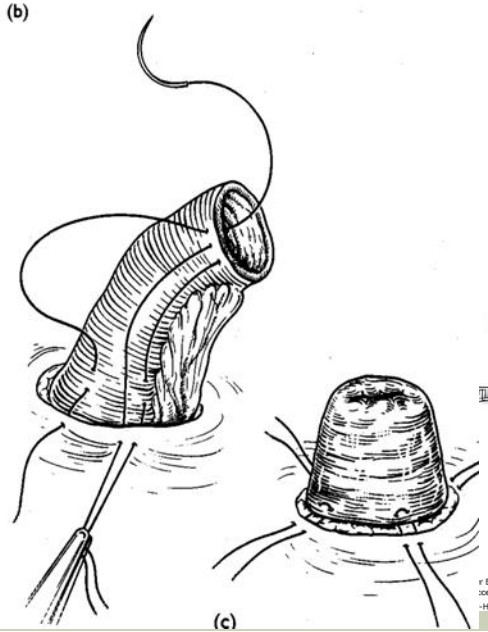
DISKOIDI RESEKTIO

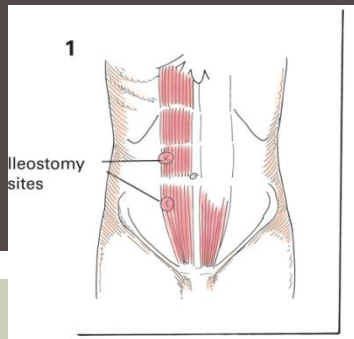


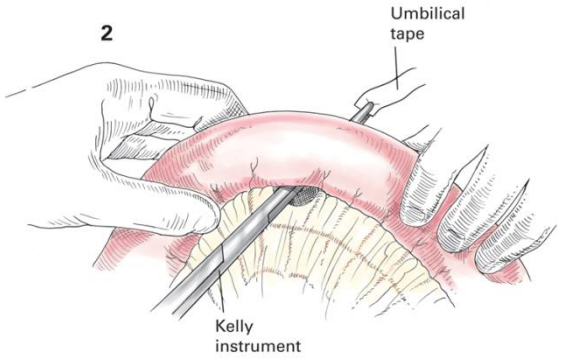
AVANTEET

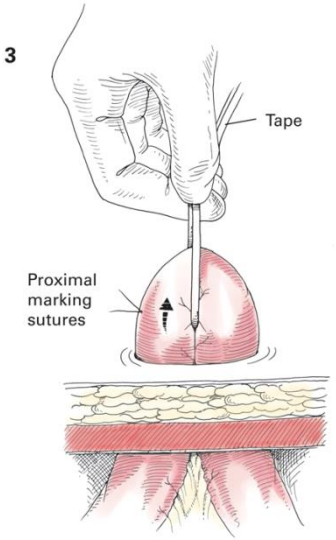
- LENKKIAVANNE
- PÄÄTEAVANNE

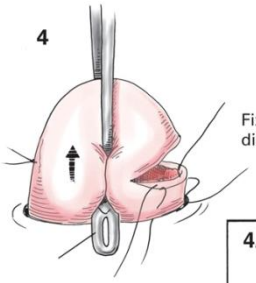


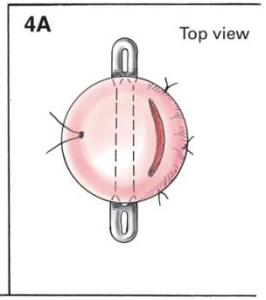


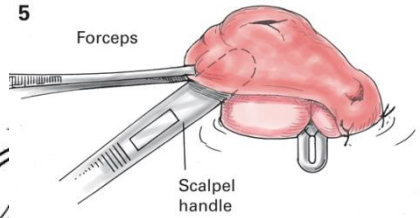


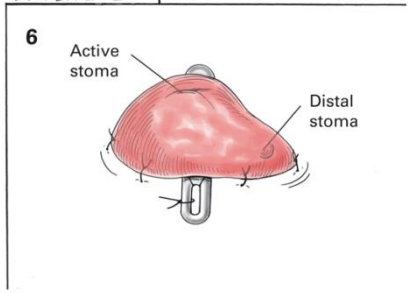












r Ellison, Robert M. Zollinger, Jr.: *Zollinger's Atlas of Surgical Operations*,
:cesssurgery.com
-Hill Education. All rights reserved.

TIEDON SULATTELUA, KYSYMYKSIÄ?

