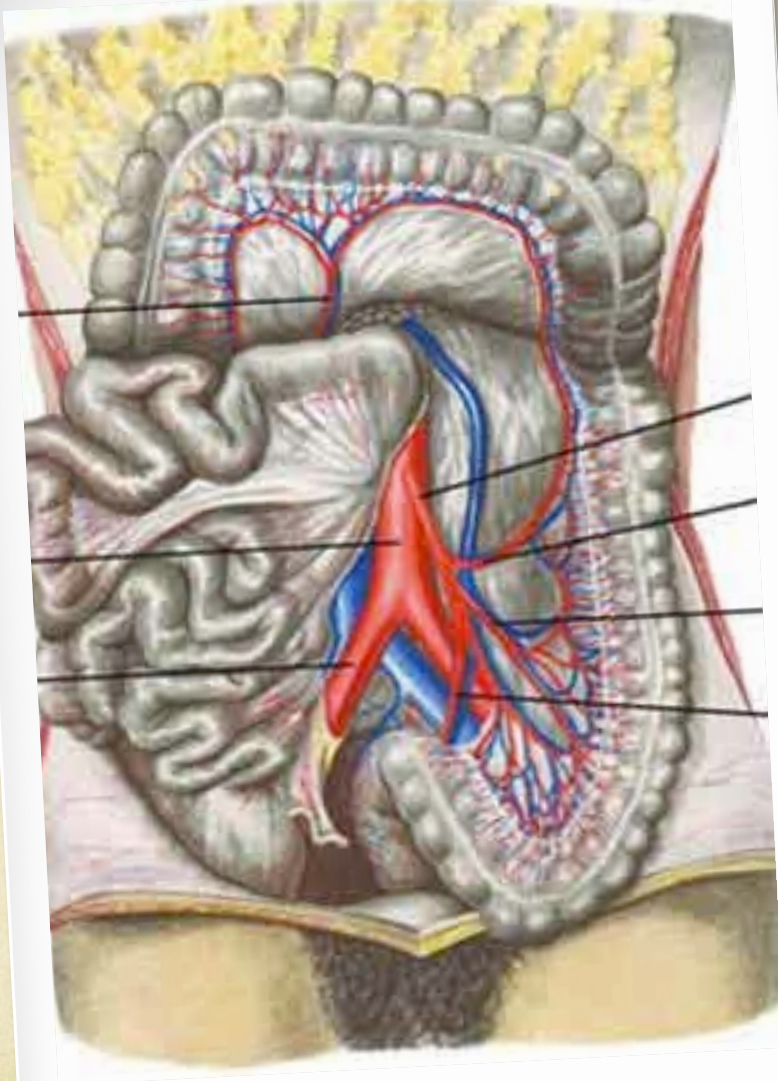




VATSAONTELON ANATOMIAA

El Pia Suvitie

TYKS Naistenklinikka

EGO-päivät Turussa 31.10-1.11.2013

Vatsanpeitteet



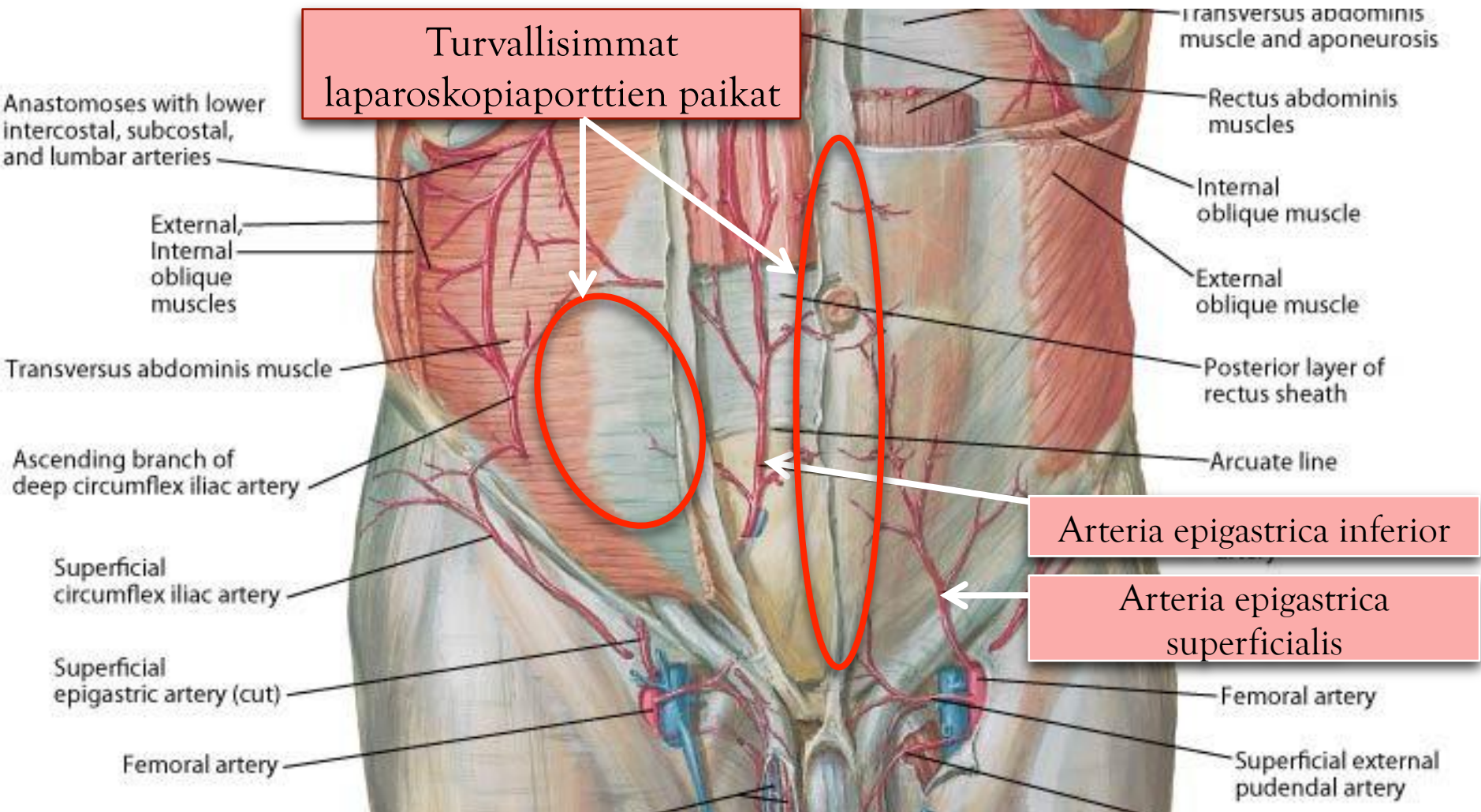

Arteria epigastrica inferior ja superior kulkevat rectustupen alueella

Vatsanpeitteet vatsaontelon puolelta



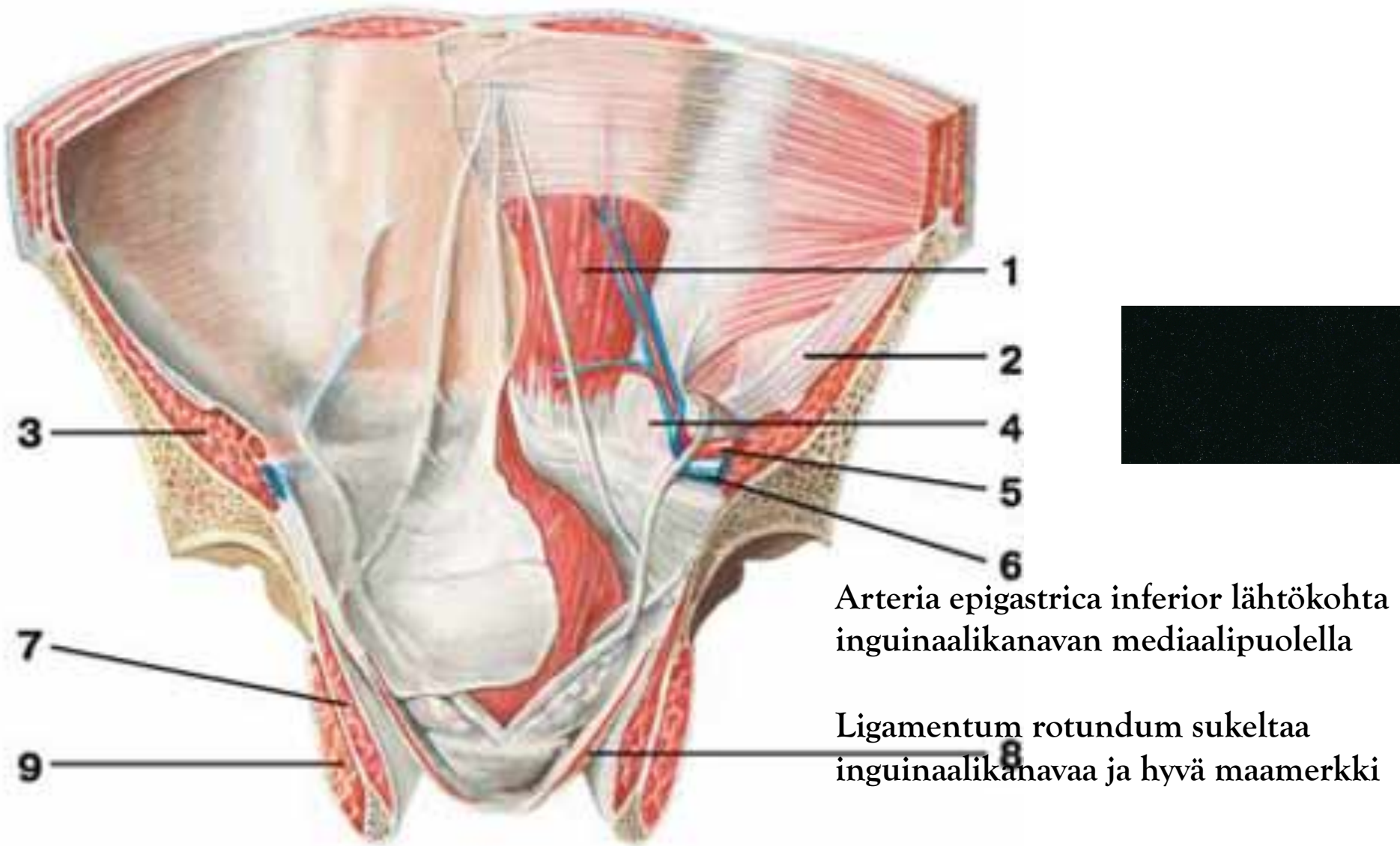

Lig.
rotundum

Oikea kornu

Kohdun fundus

Lig. ovarii
propria

Lig. latum

Cervix

Vasen tuuba ja
ovario

Lig. sacrouterina

Fimbriat



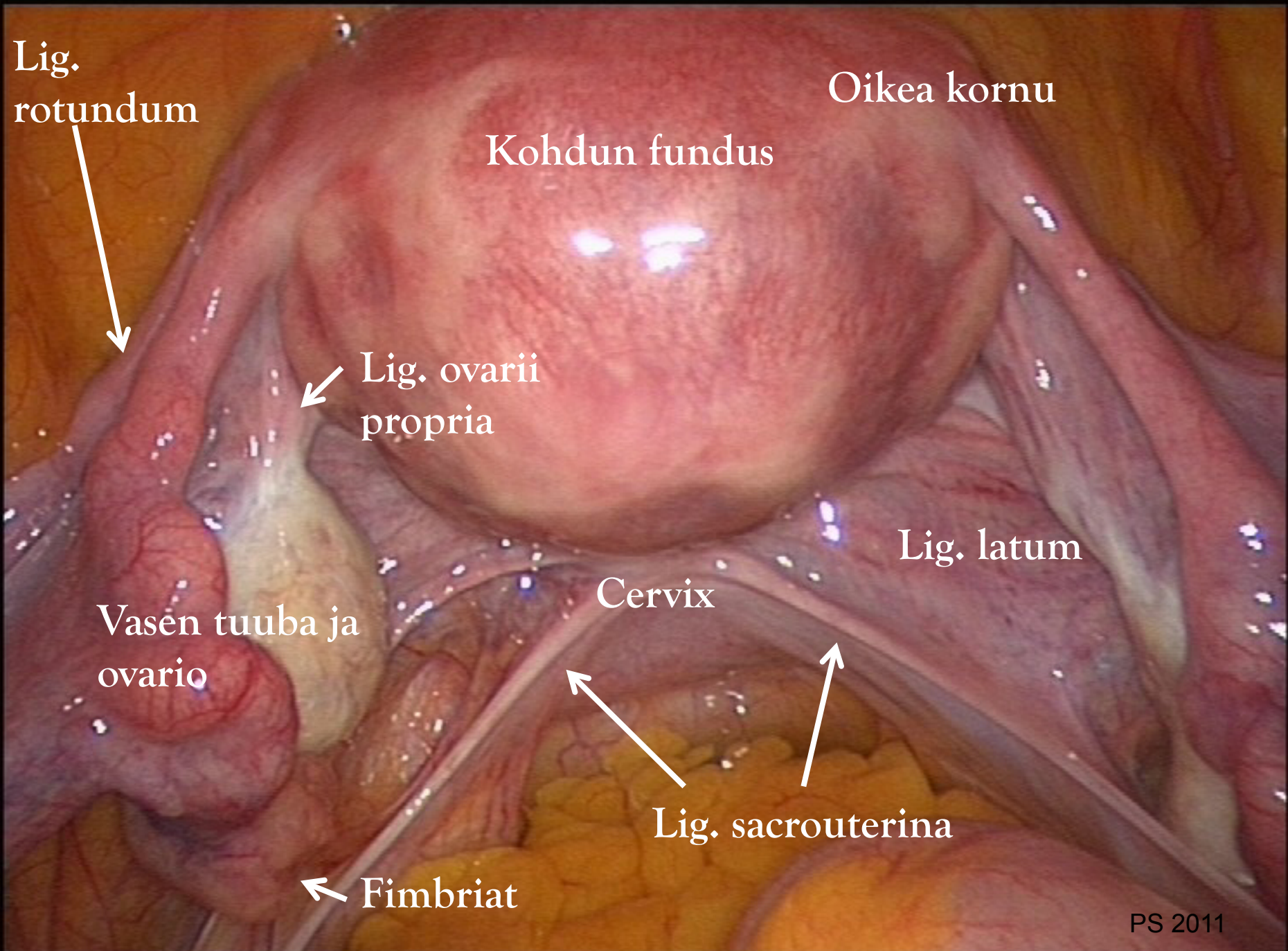

NORMAALI OVARIO JA TUUBA



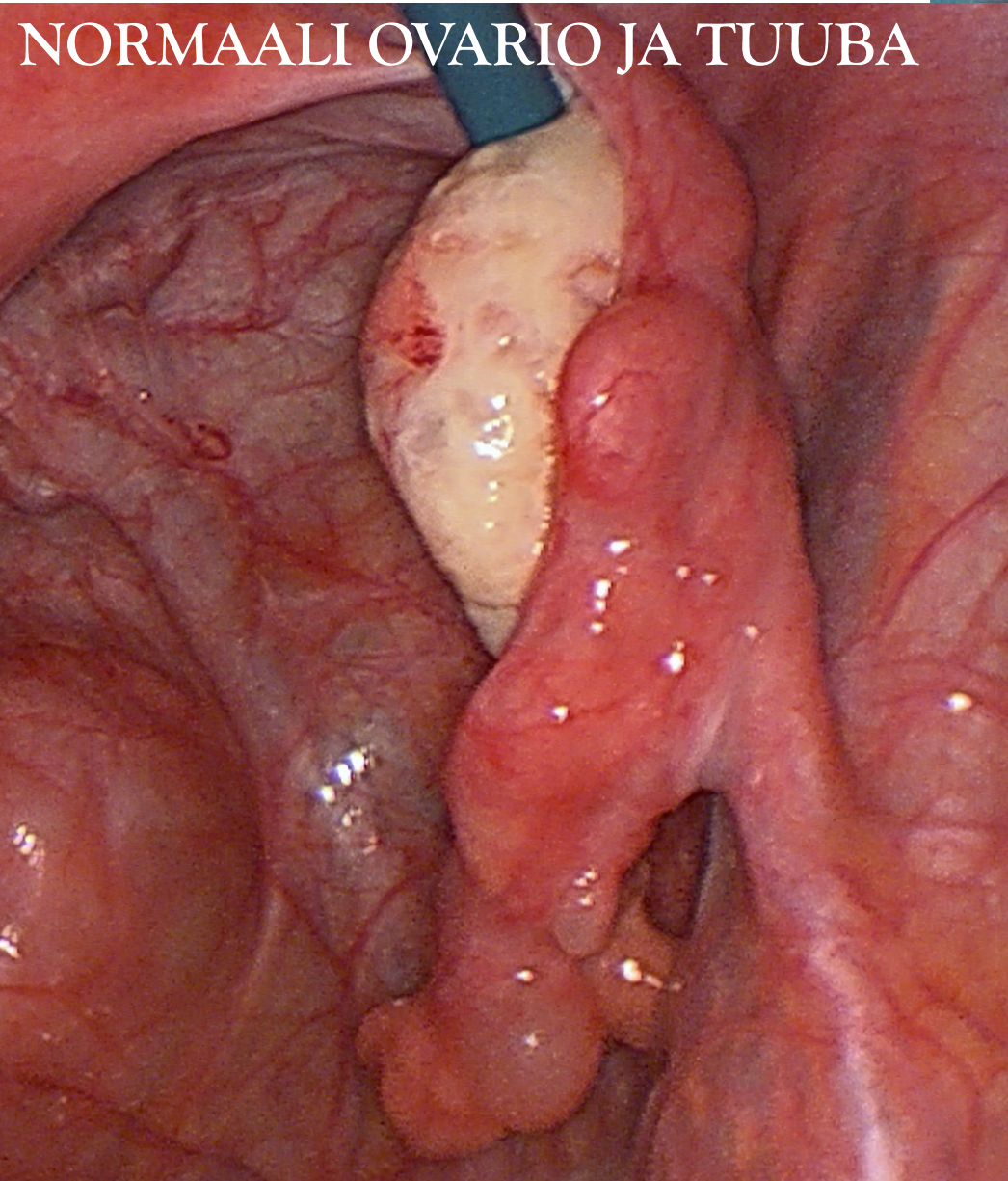

FOLLIKKELI



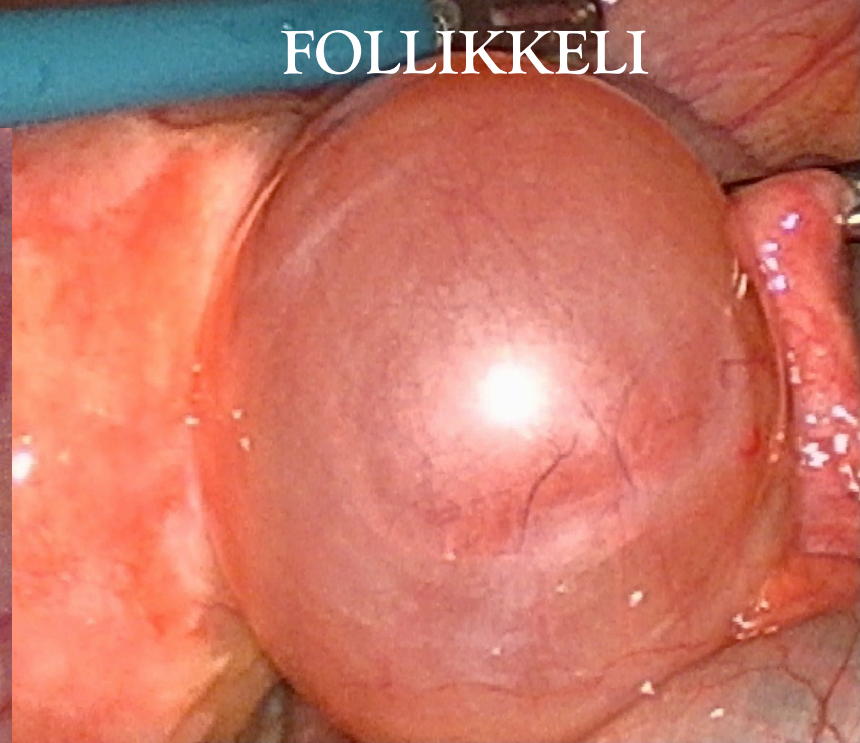

CORPUS LUTEUM



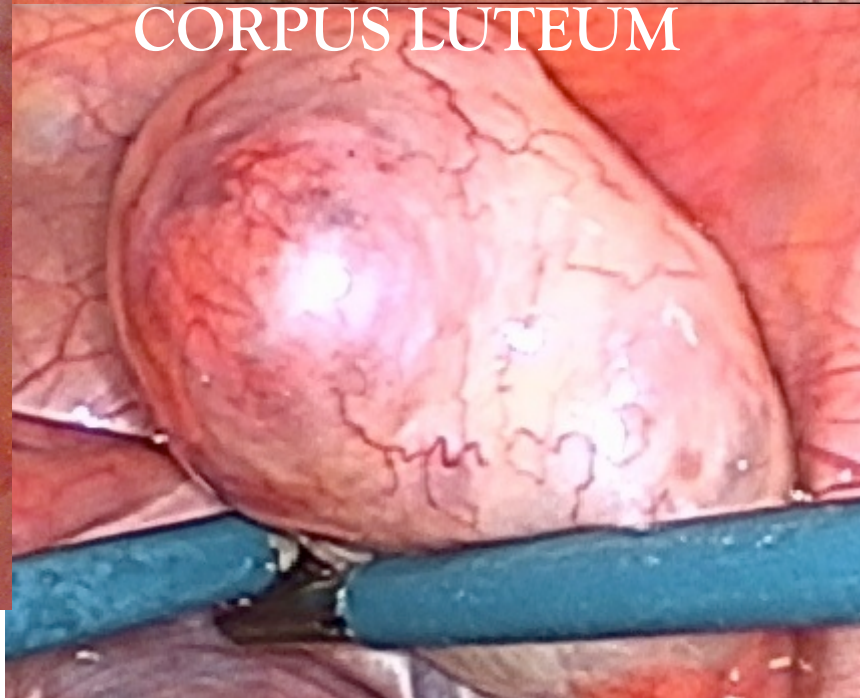

Sacrouterinaligamentit ja fossa Douglas

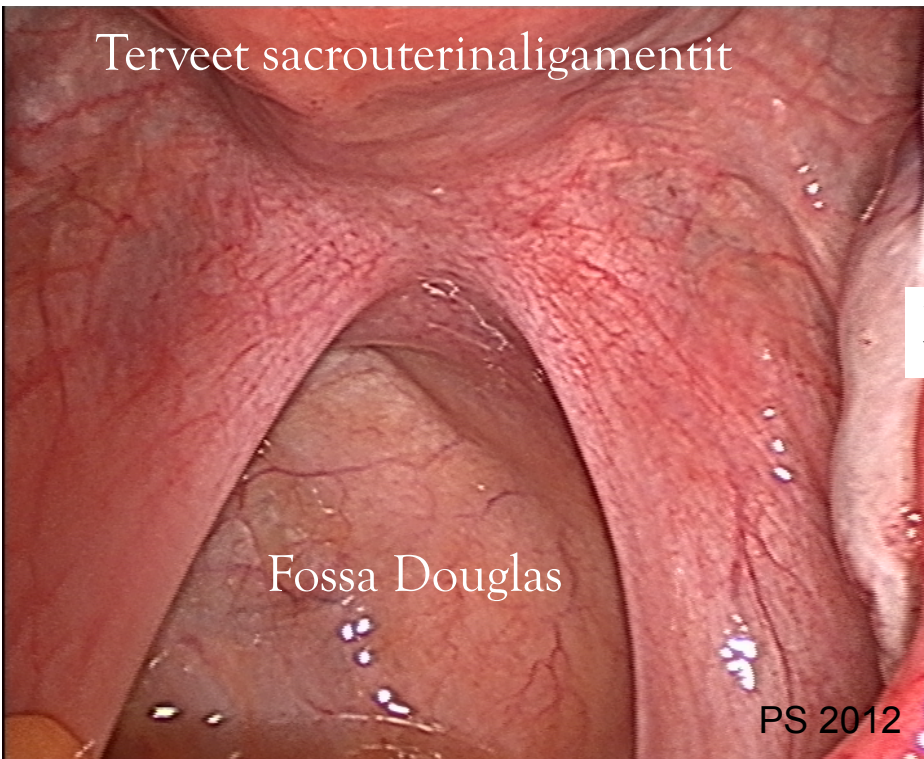

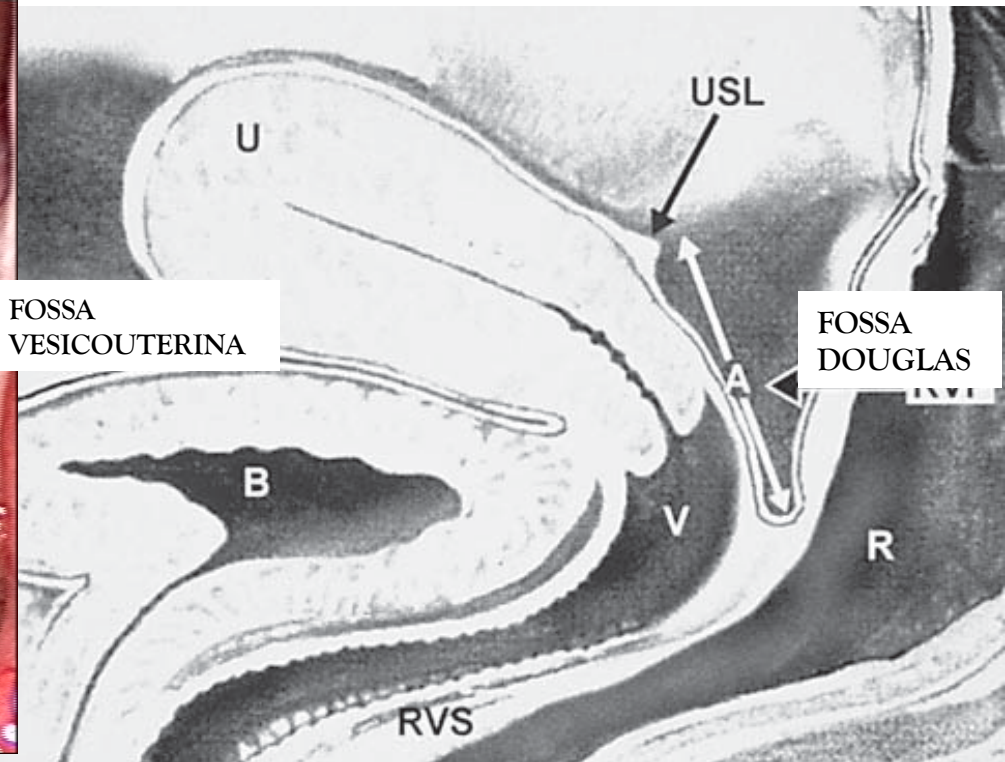

Fig. 1. Schematic diagram of the anatomy of the pouch of Douglas. A = Depth of the pouch; B = bladder; R = rectum; RVP = recto-vaginal pouch; RVS = rectovaginal septum; U = uterus; USL = uterosacral ligament; V = vagina; VUP = vesicouterine pouch. From Vercellini et al. [21], with permission.

Lantion verisuonet



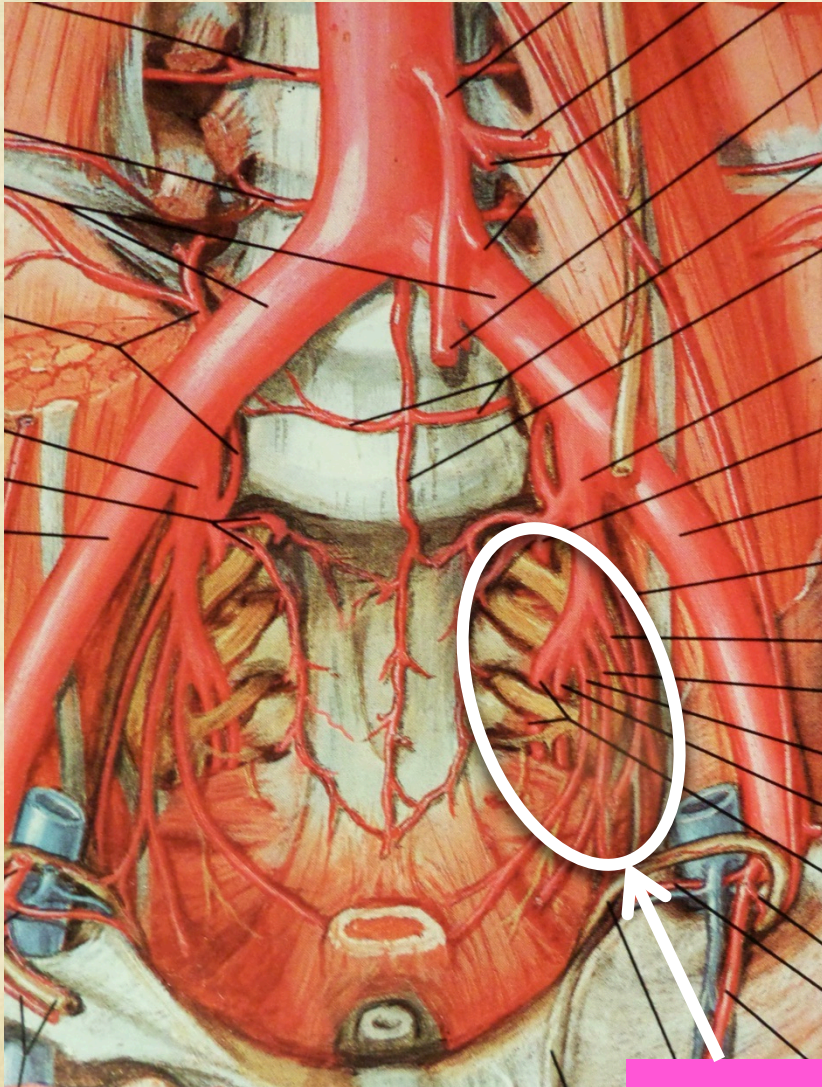

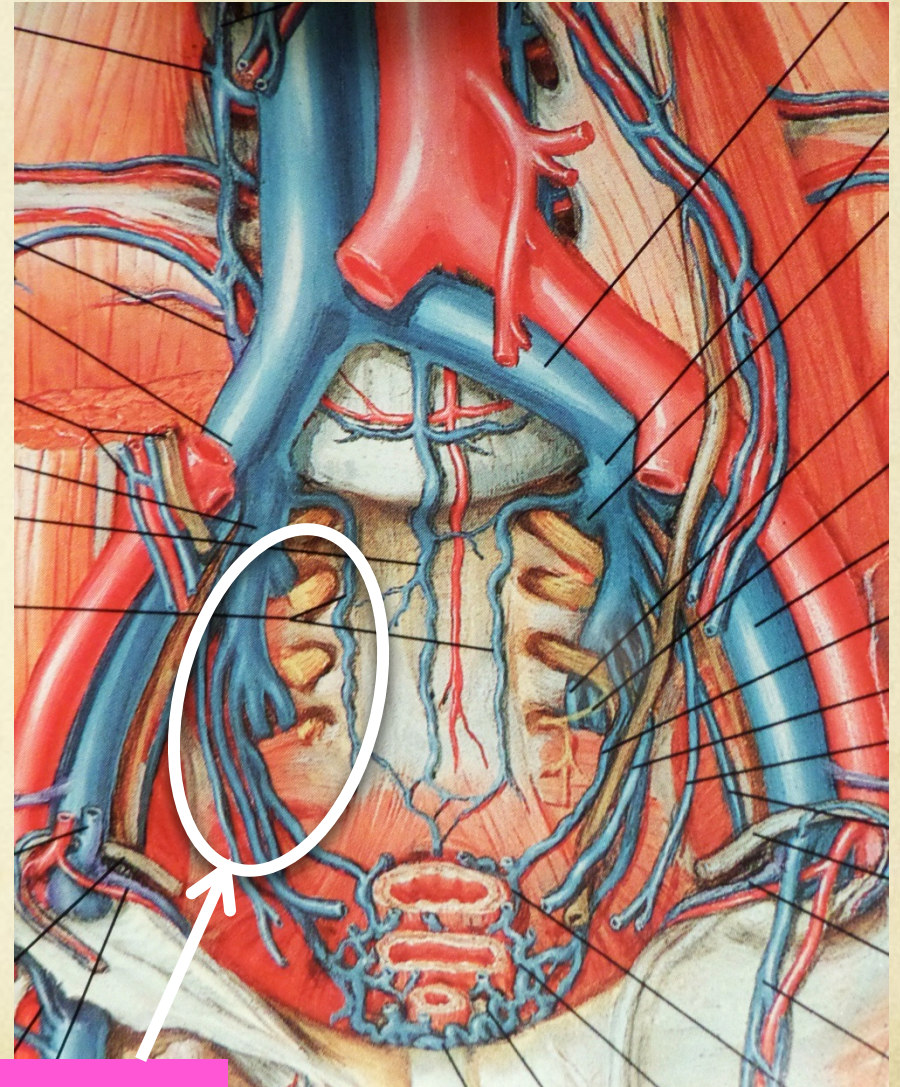

“Tiger zone”



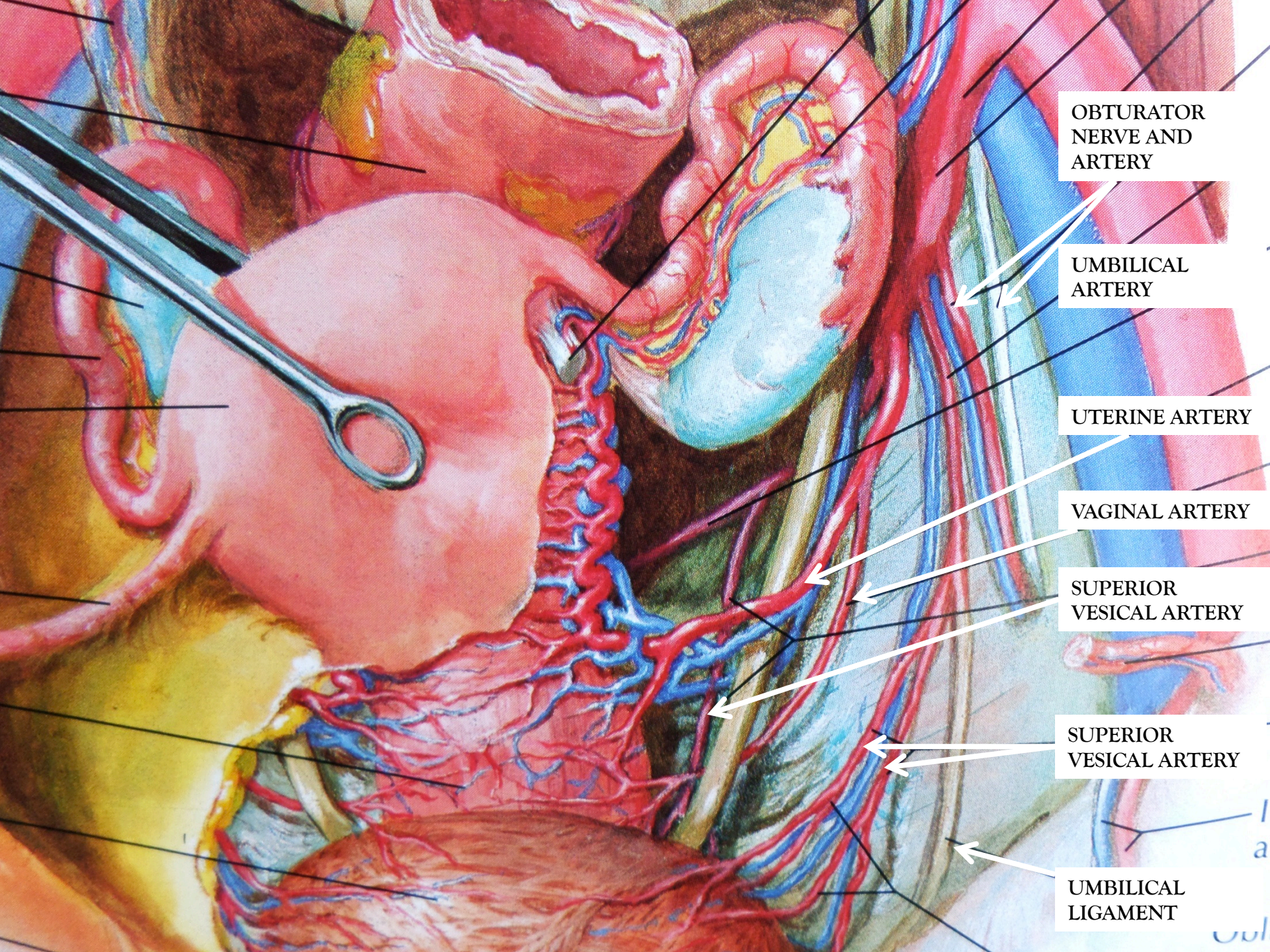

OBTURATOR
NERVE AND
ARTERY

UMBILICAL
ARTERY

UTERINE ARTERY

VAGINAL ARTERY

SUPERIOR
VESICAL ARTERY

SUPERIOR
VESICAL ARTERY

UMBILICAL
LIGAMENT

Lantion avaskulaariset tilat



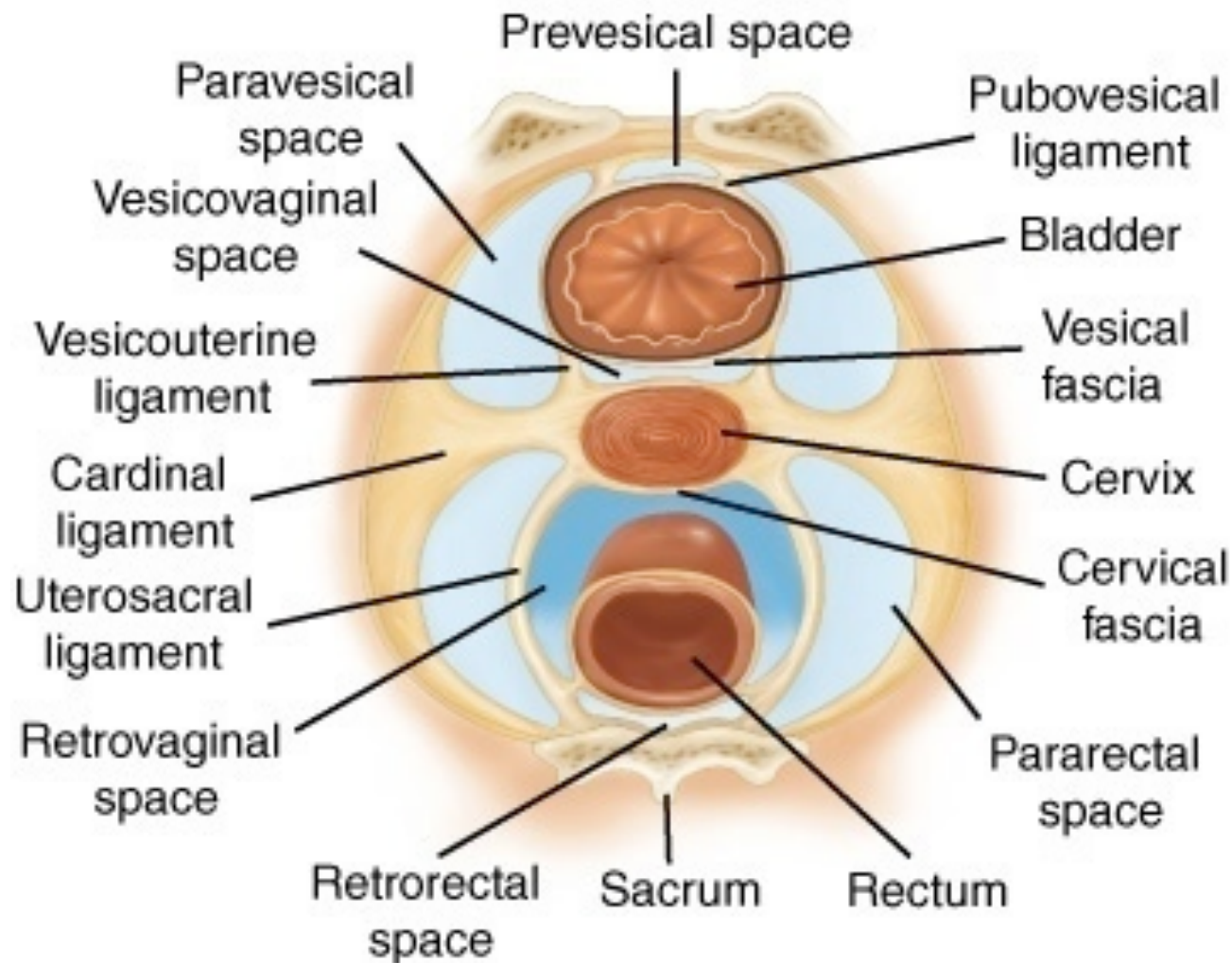

Source: Brunickardi FC, Andersen DK, Billiar TR, Dunn DL, Hunter JG, Matthews JB, Pollock RE: *Schwartz's Principles of Surgery, 9th Edition*: <http://www.accessmedicine.com>

Copyright © The McGraw-Hill Companies, Inc. All rights reserved.

The most common natural predator
to the ureter is the gynecologist

»anonymous urologist

Ureterien kulku



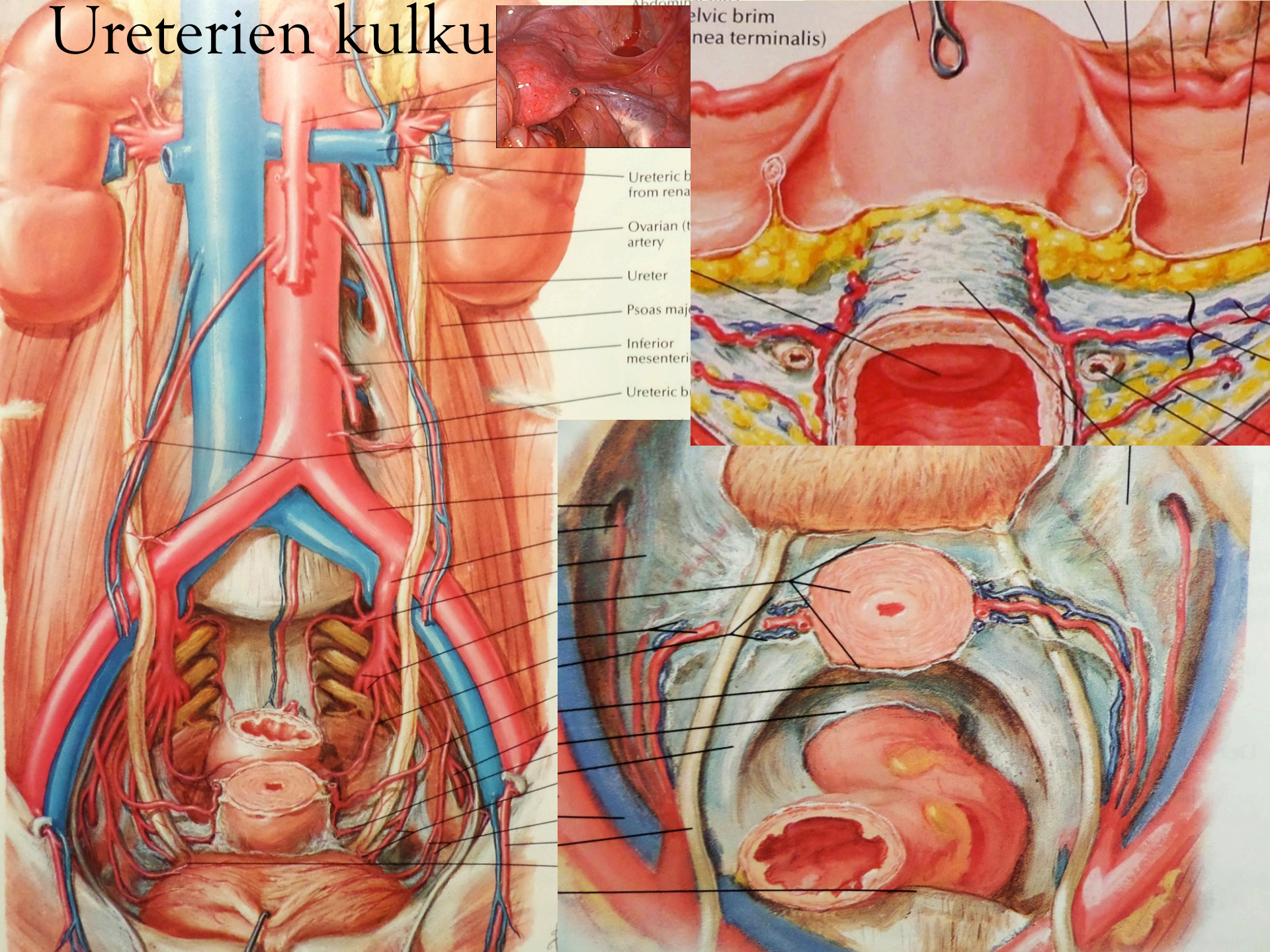

Ureterin kulku kohdunpoistossa

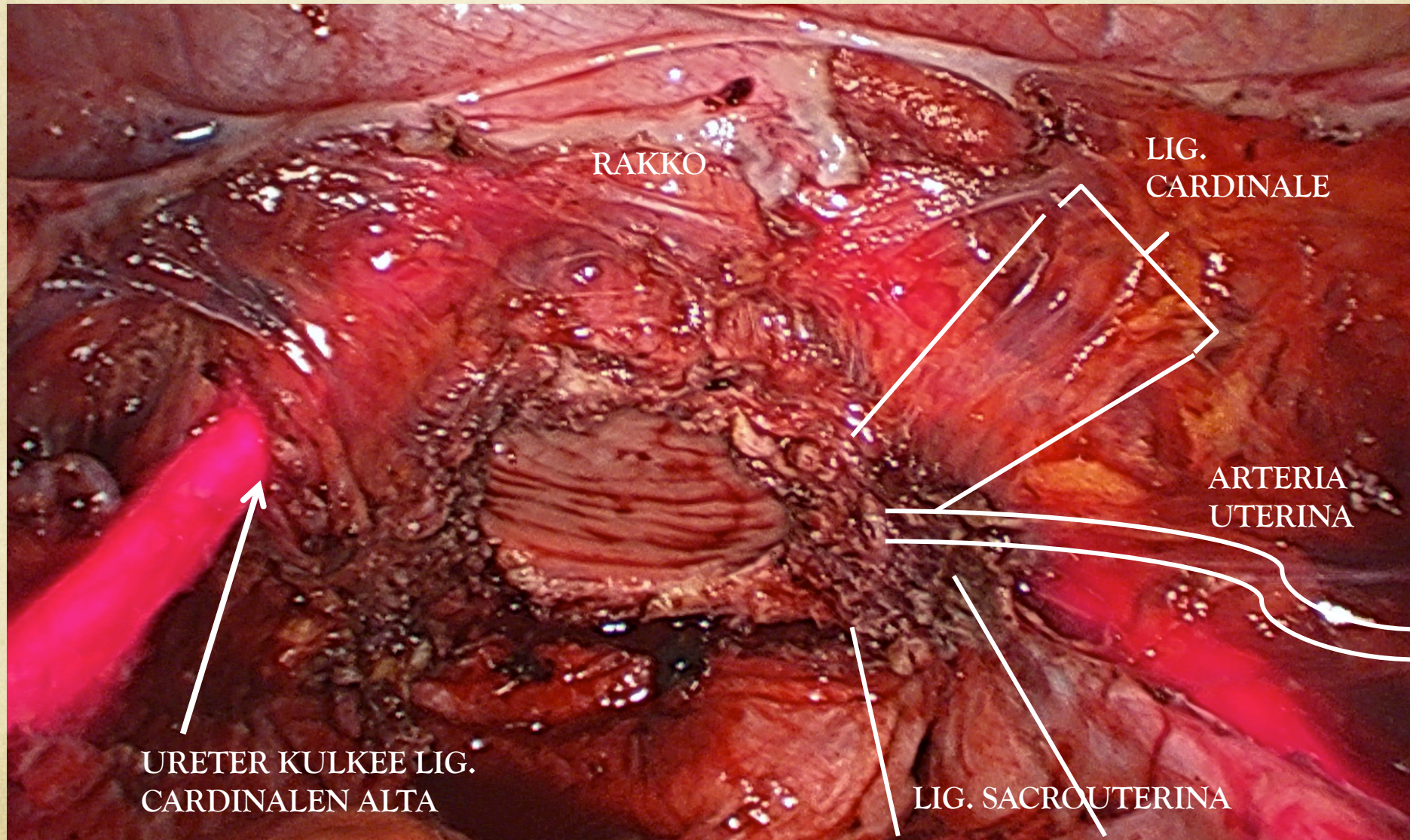

Kohtu poistettu –
a. uterina katkaistu lateraalisesti



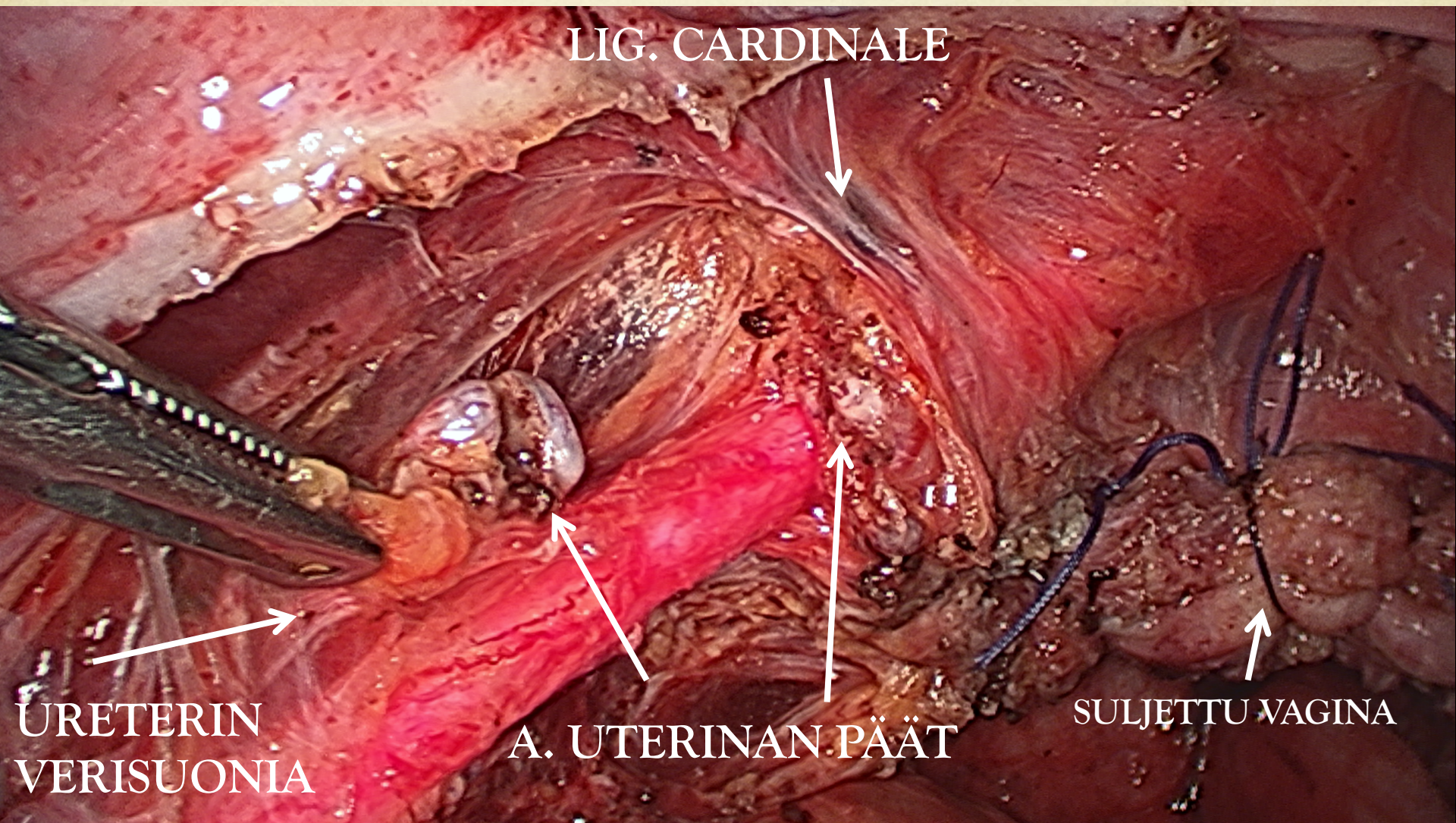

Uterinoiden katkaisu ja ureterin sijainti

Kohtu oikeassa asennossa

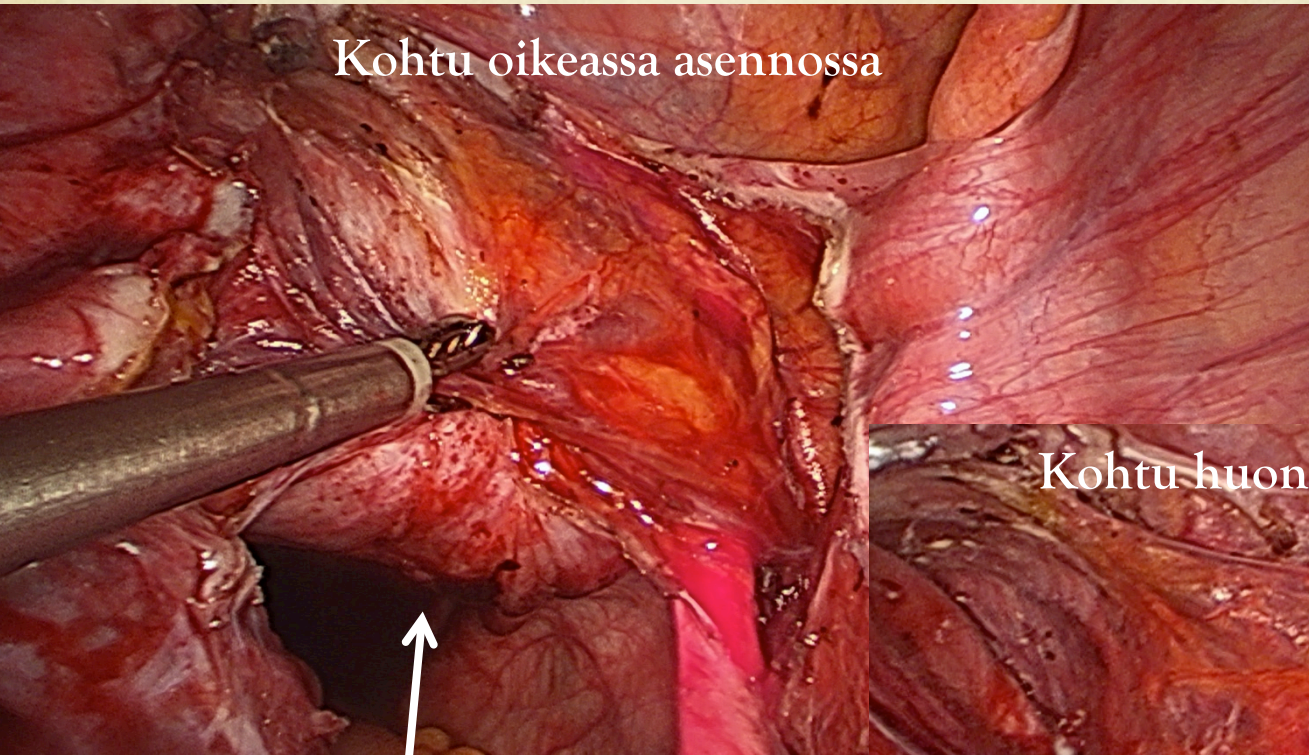

Cervix ylös ja viistoon
työnnettynä – ureter laskee alas
ja lateraalisesti

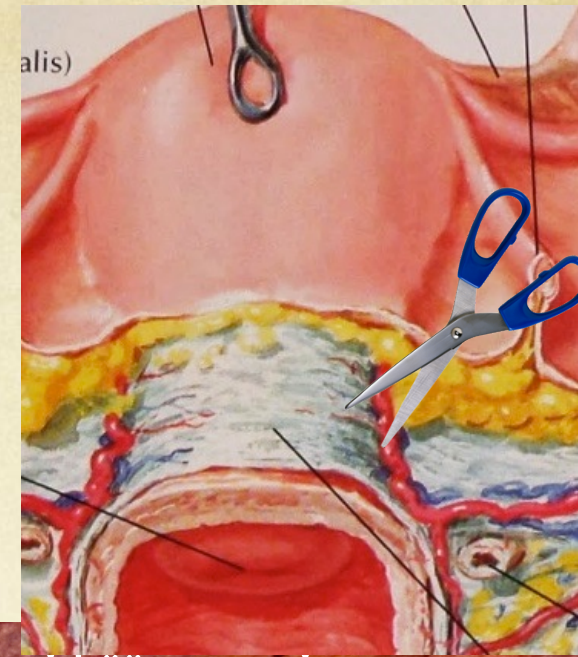

Kohtu huonosti käännetty ja nostettu



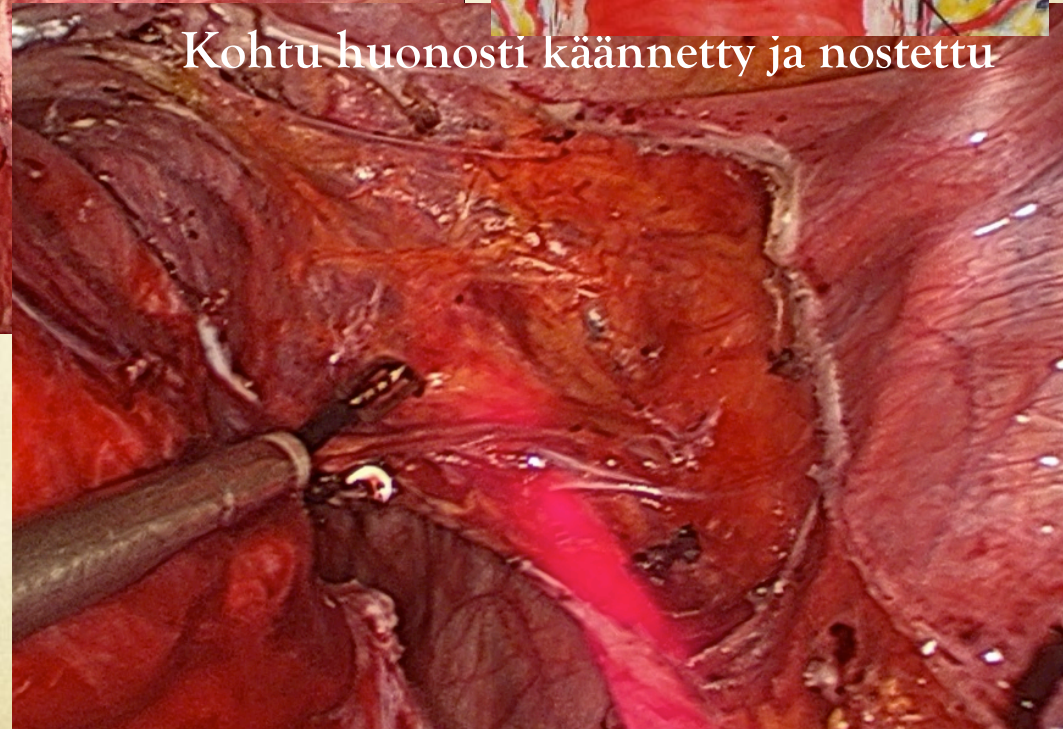

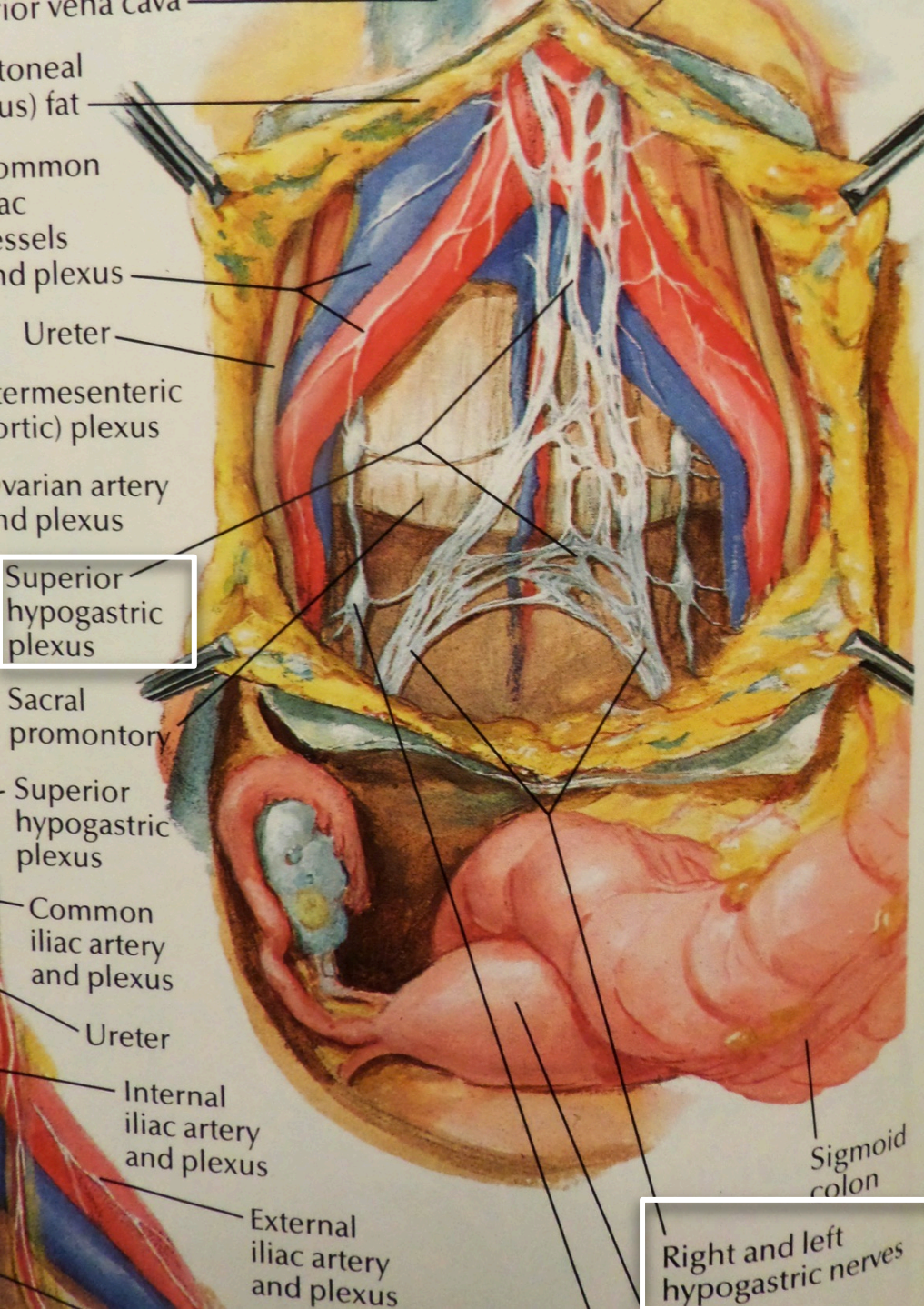

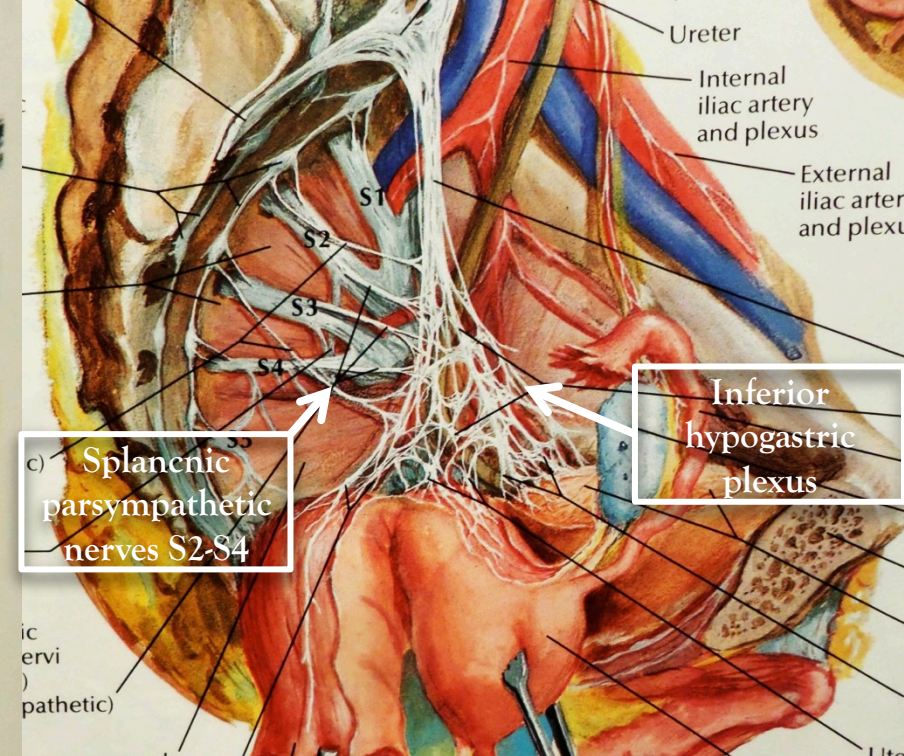

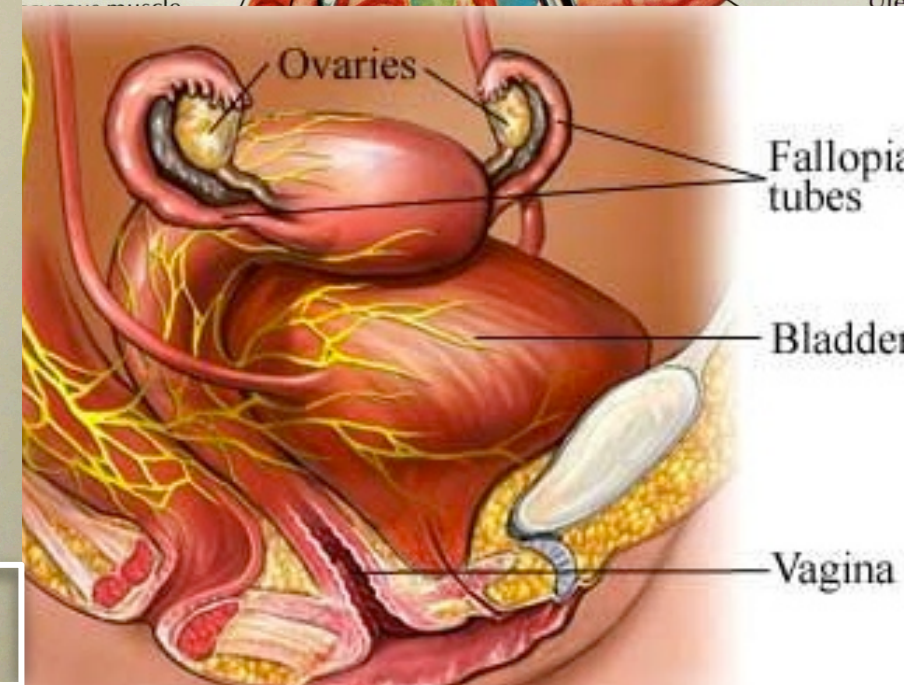

Hypogastrinen hermo laparoskopiasa

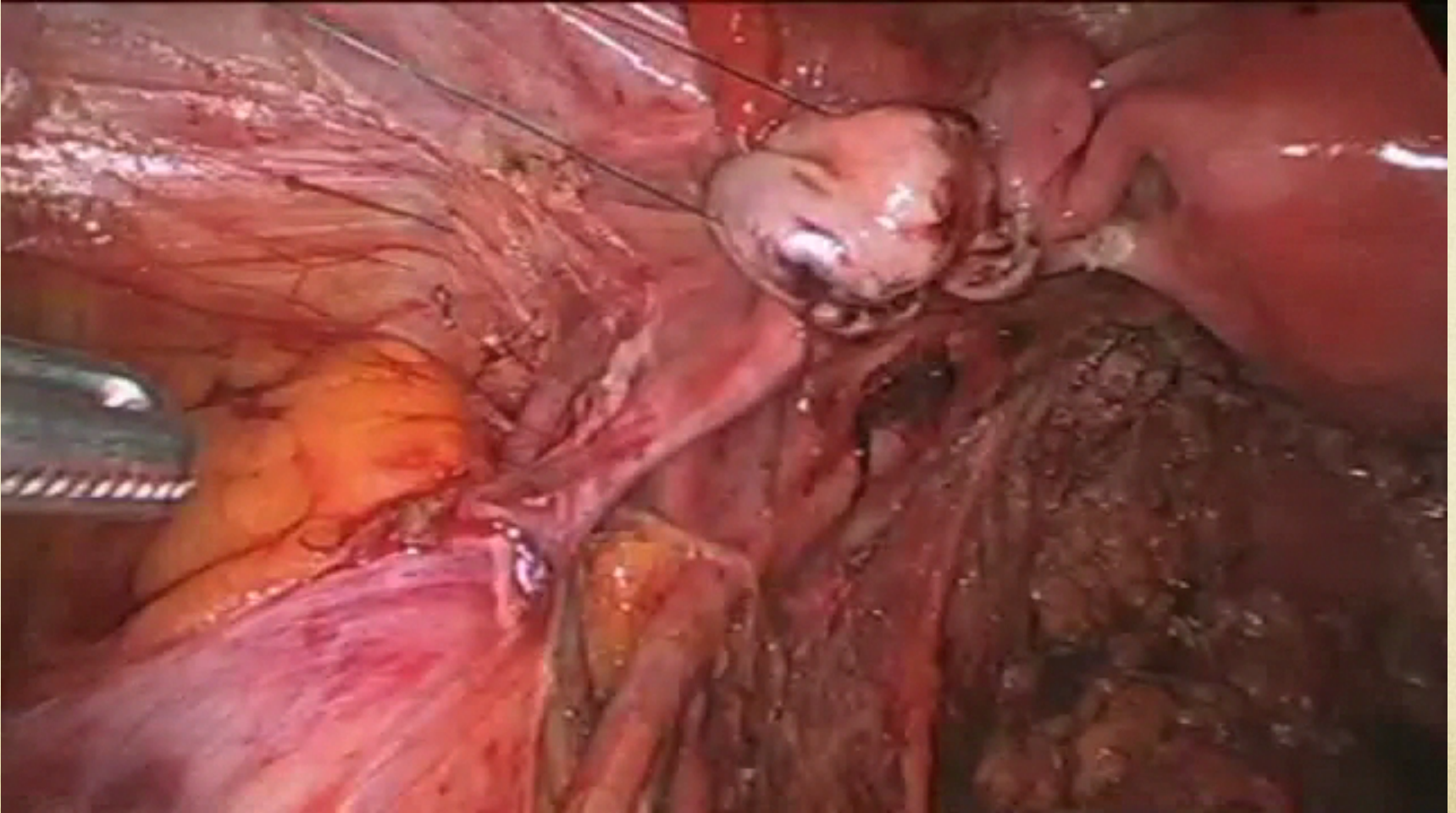

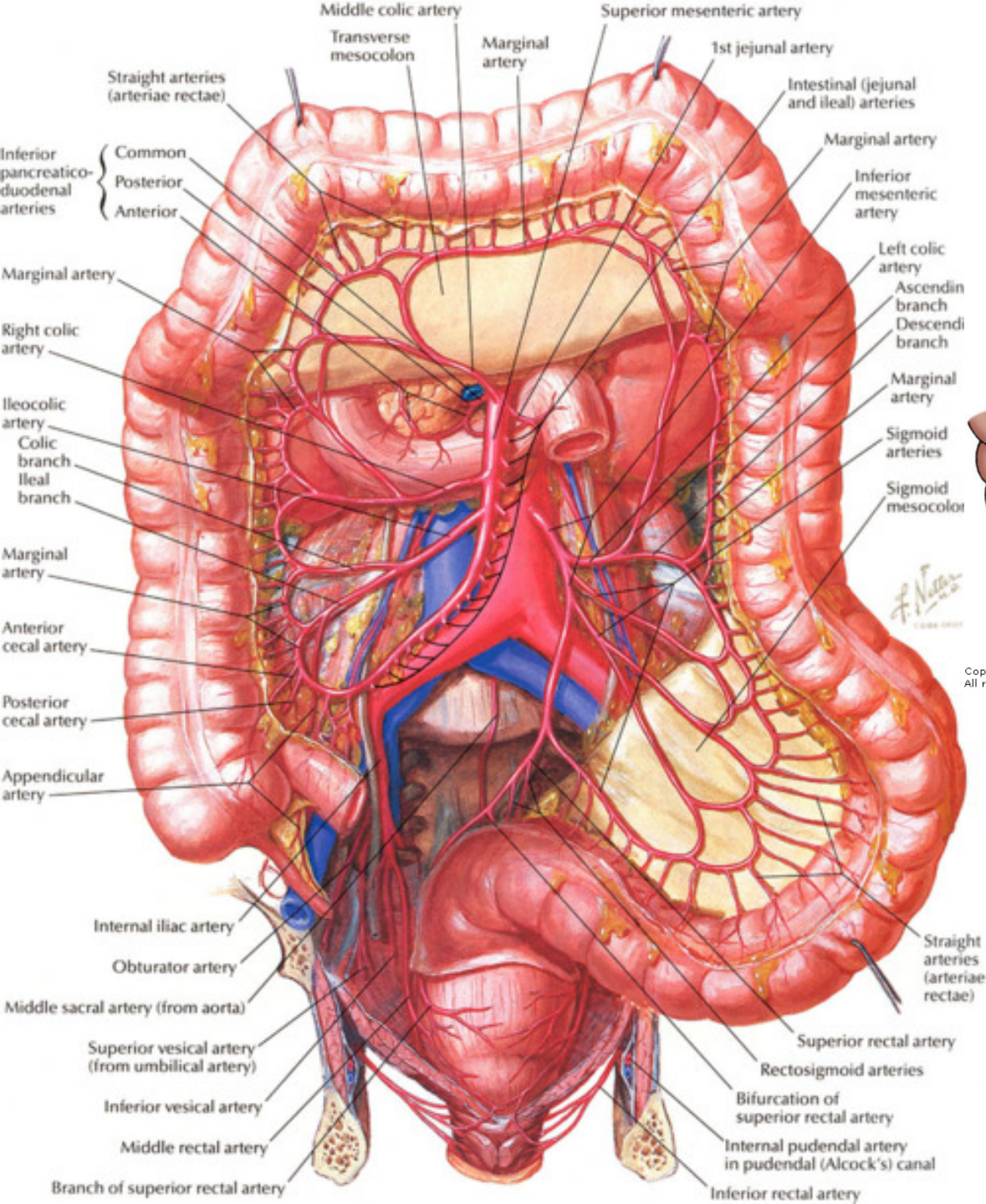

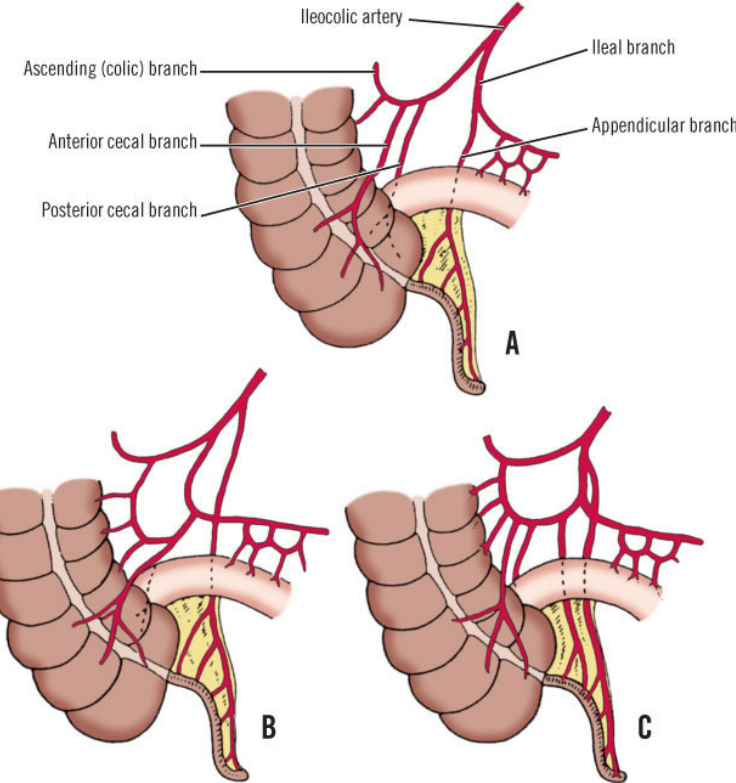

Copyright ©2006 by The McGraw-Hill Companies, Inc.
All rights reserved.



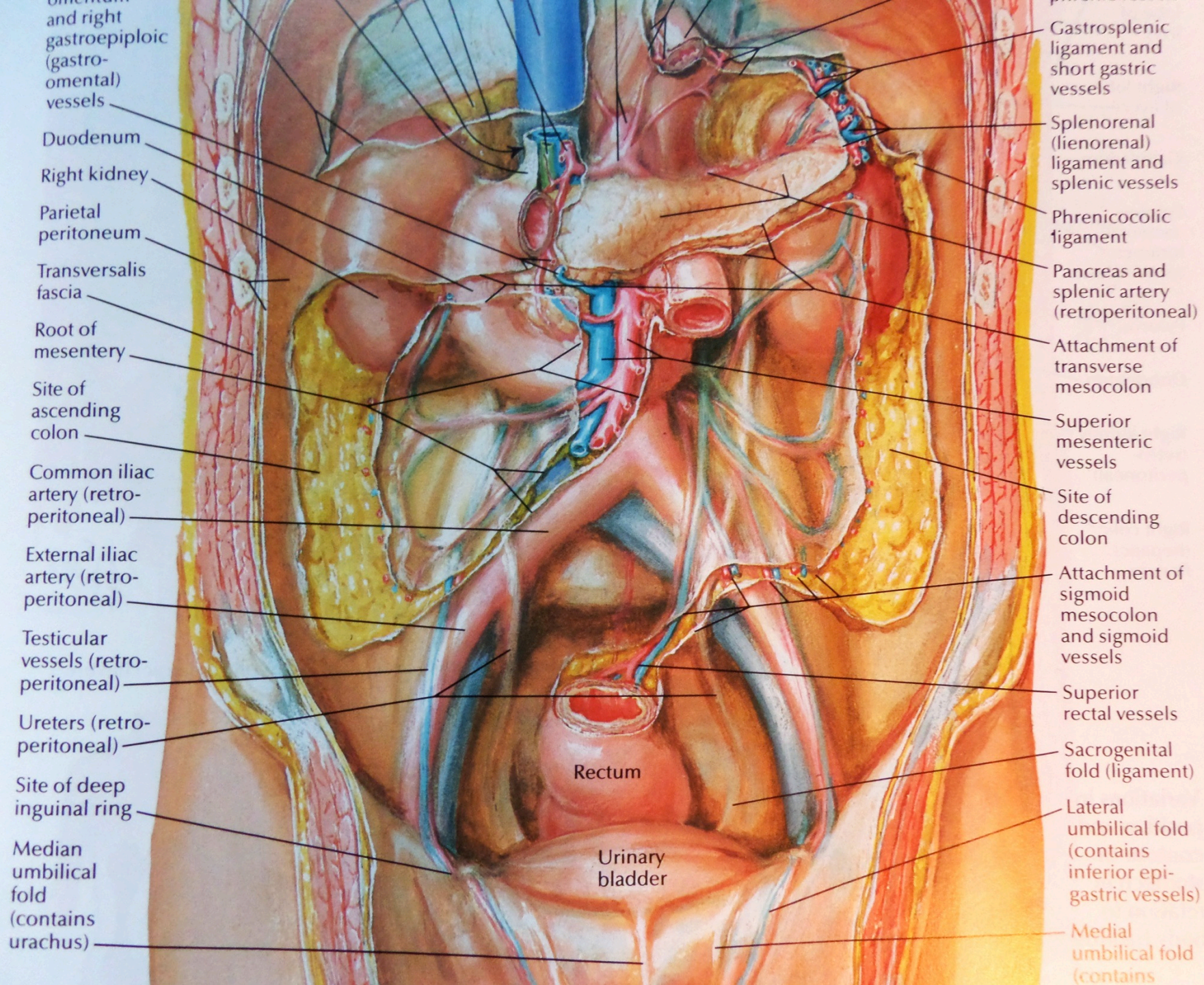

Koolonin ja rektumin seinämät





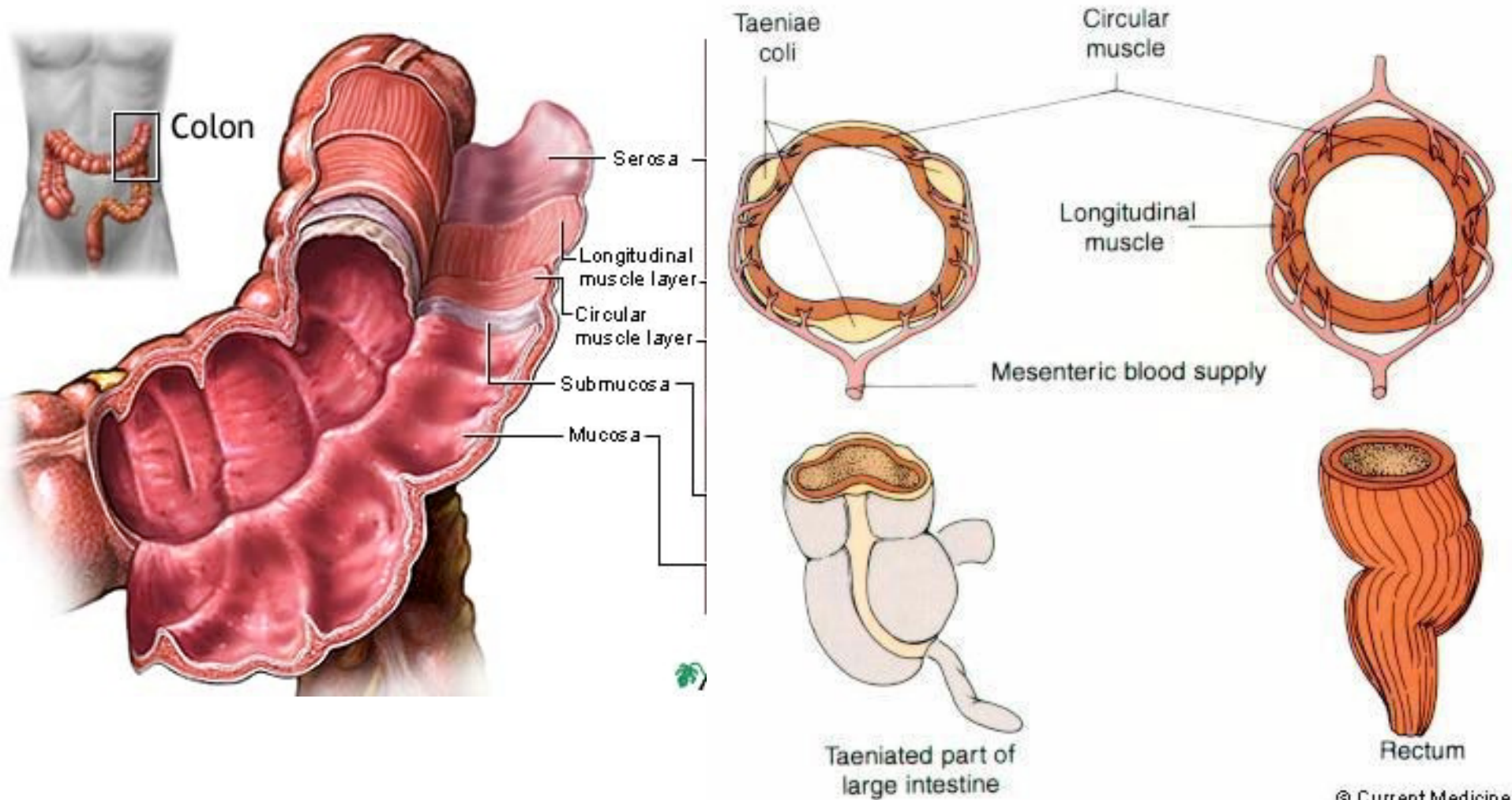

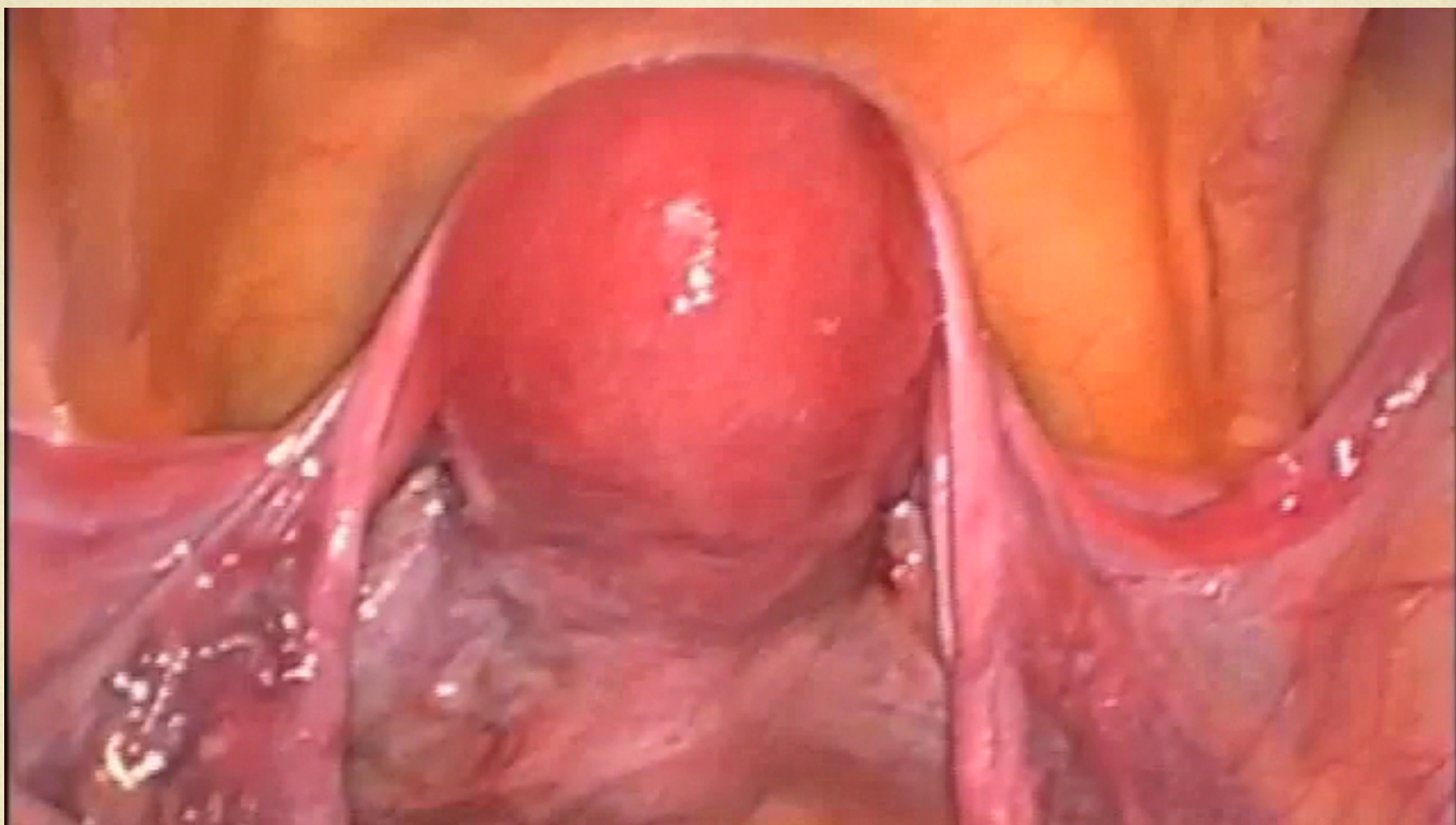

ETTEI OLIS LIAN HELPPOO...

